ISSN: P-1999:6527 E-2707:0603

Sperm Characteristics in Hypothyroid Male Albino Rats Treated With *Vitex* Agnus Castus Extract

Sumayah Faruq Kasim^{1*} and Fouad Ziedan Hamzah²

¹College of Health and Medical Techniques, Middle Technical University, Baghdad, Iraq ²Faculty of Veterinary Medicine, University of Kufa, Kufa, Iraq *Corresponding Author: , sumayah.faruq@mtu.edu.iq

Doi: https://doi.org/10.37940/AJVS.2023.16.2.8

Received:23/8/2023 Accepted:11/11/2023

This article is licensed under a CC BY (Creative Commons Attribution 4.0) http://creativecommons.org/licenses/by/4.0/.

Abstract

To evaluate the probable protective effect of vitex agnus castus extract on sperm characteristics in hypothyroid male albino rats. Forty adult male albino rats (200-250 g) were divided into 4 groups, 10 rats in each group. Negative control (First Group) got normal saline every day. After hypothyroidism, groups 2-4 received vitex agnus castus extract and/or levothyroxine (L-T4). (Second Group) received normal saline as a positive control, (Third Group) received vitex agnus castus extract (300 mg/kg body weight), and (Fourth Group) received L-T4 (0.1 mg/kg/day). HYPO (positive) increased TSH but decreased T3 and T4, while HYPO+ THYROXIN and HYPO+V.A.C decreased TSH and increased T3 and T4 compared to the HYPO (positive). THYROXIN and V.A.C decreased Malondialdehyde (MDA), but HYPO (positive) increased it. Catalase (CAT), Glutathione Peroxidase (GPX) and Superoxide dismutase (SOD) decreased in the HYPO (positive) group compared to the control treatment and increased in THYROXIN and V.A.C treatments compared to HYPO (positive) group. Indicators of sperm characteristics showed that the HYPO (positive) treatment caused a significant decrease in (sperm count, general motility, progressive motility, viability, and morphology) compared to the control, while both treatments of HYPO, whether with THYROXIN or V.A.C, increased all five indicators significantly despite the lack of difference between them and control in terms of impact. Vitex agnus castus' antioxidant characteristics make it a potential preventative measure against hypothyroidism's deleterious impact on sperm quality and antioxidant testicular levels.

Keywards: Sperm characteristics, Hypothyroidism, vitex agnus castus, Anti-oxidants, Antithyroid

خصائص الحيوانات المنوية في ذكور الجرذان البيضاء التي تعانى من قصور الغدة الدرقية والمعالجة بمستخلص عشبة كف مريم

الخلاصة

الهدف من هذه الدراسة هو تقييم التأثير الوقائي المحتمل لمستخلص عشبة كف مريم على خصائص الحيوانات المنوية في ذكور الجرذان البيضاء التي تعاني من قصور الغدة الدرقية. تم تقسيم 40 جرذ بالغ من الذكور (200-250 جم) إلى 4 مجموعات ، 10 فئران في كل مجموعة. حصلت مجموعة التحكم السلبي الاولى على محلول ملحي طبيعي كل يوم. بعد قصور الغدة الدرقية ، تلقت المجموعات 2-4 مستخلص عشبة كف مريم و / أو ليفوثير وكسين. تلقت المجموعة الثانية محلول ملحي عادي كل يوم. بعد قصور الغدة الدرقية ، تلقت المجموعات 2-4 مستخلص عشبة كف مريم و / أو ليفوثير وكسين. تلقت المجموعة الثانية محلول ملحي عادي كعنصر تحكم إيجابي ، تلقت المجموعة الثالثة مستخلص عشبة كف مريم و / أو ليفوثير وكسين. تلقت المجموعة الثانية محلول ملحي عادي كعنصر تحكم إيجابي ، تلقت المجموعة الثالثة مستخلص عشبة كف مريم (300 مجم/كجم من وزن الجسم) ، وتلقت المجموعة الرابعة (1.0 CH لحم مجمركجم/يوم). زاد مستوى TSH في مجموعة التائية والرابعة والرابعة والرابعة حيث انخفض مستوى التحلي الني معنوى معنوى لكن انخفض مستوى للمحموعة الرابعة والرابعة والرابعة حيث الخفض مستوى معنوى الحمو عة الثائية والرابعة والز العمتوا في المحموعة الثانية. والز العموعة الثانية والرابعة والز العبة والرابعة والز العموعة الثانية. مقار نه معنوى حلي معنوى معنوى ملي على محموعة الثانية والرابعة والز العمو عن الثالثة والرابعة والز العبة والز العبودي المحموعة الثانية. ولي معرو حلي حلي حموعة الثانية والز ابعة والز ابعة والز العموعة الثانية. ولمحموعة الثانية والز ابعة والز ابعة والز ابعة والز العموعة الثانية. ولمحموعة الثانية والز ابعة والز العرفي والحموني الثالثة والز ابعة والز العبودي والز مع معنوى الثالثة والر ابعة والز العبودي والت المنوية والز معنوى معنوى والز معموعة الثانية. والز من 20 معموعة الثانية والز معنوى مؤسر ال حصائص الحيوانات المنوية في محموعة الثانية. والز معنوى حموى والز معموعة الثالثة والز ابعة معموعة الثانية. والز من 20 معموعة الثانية والز من 20 معنوى في كل معموعة الثانية والز من 20 معمو والمعموعة والز العبودي معموعة التحكم الإيجابية، والحركة التقدمية، والحيوية، والسيكل) معارنةً معموعة التحكم السلبية، بينما زاد كل من المجموعتين الثالثة والر العة جميع المؤشر ات الحمسة بشكل ملحوظ بالرغم من عدم وجوذ والز معمومة مالمية. و

Vol. 16 Issue:2, (2023)

ISSN: P-1999:6527 E-2707:0603

Introduction

Hypothyroidism, the most frequent form of pathologic hormone insufficiency, is a kind of thyroid dysfunction (1). The disruption of the neuroendocrine axis, which includes the hypothalamic-pituitary-gonadal axis, due to hypothyroidism is a novel and essential component that affects testicular function (2).

Some researchers have found a weak link between hypothyroidism and diminished sperm quality, whereas others have found no such association (3, 4). Numerous studies looked for a connection between thyroid and reproductive function, which may reflect the crucial role of thyroid hormone in human and rodent gonad development (5, 6). Thyroid hormones have been shown to have an effect on testicular function in mammals by acting on and altering the function of the testis (7). Researchers proved that short-term hypothyroidism has no effect on male fertility, whereas long-term hypothyroidism has been linked to impaired reproductive function (8). However, with hypothyroidism, the quantity of Sertoli cells is affected, as the shape and mobility of the sperm, resulting in a reproductive defect (9).

The hypothalamic-pituitary-gonadal axis, normal morphology of reproductive system cells, and reproduction can all be negatively impacted by thyroid diseases, as has been described in previous research (10).

Many studies have findings altered the traditional concept of the testis as an organ insensitive to thyroid hormone, indicating that thyroid hormone may have real impacts on the testis (11).

Physiologically, thyroid hormones are recognized to play a role in reducing the oxidative stress generated by Reactive oxygen species (ROS) (12). Hypothyroidism, oxidative stress, and possibly dysfunctional testes and infertility have all been linked to thyroid hormones absence (13). Male hypothyroidism is accompanied by anomalies in the gonads, or hypogonadism, and a decrease in serum testosterone (14). The shape and movement of sperm can be affected by hypothyroidism as well (15).

Many years ago, reports of a lack of metabolic response from the testes to thyroid hormones sparked debate over the effect of thyroid illness on male fertility (16). In addition to their role as a major regulator of cellular metabolism, thyroid hormones also play a crucial role in oxidative stress (17).

The chaste tree, or Vitex agnus castus, is a member of the family Verbenaceae and can be found all along the Anatolian coastline (18). Because of its history of usage in treating gynecological issues, including ovarian insufficiency, uterine hemorrhage, premenstrual syndrome, fibroid cysts, infertility, and acne, it has been called a "women's herb" for more than 2500 years, ever since the time of Hippocrates (19-22). Long employed in Anatolian folk medicine as a diuretic, digestive, antifungal, and treatment for anxiety, premature birth, and stomachache, among other conditions (18, 23). Extracts of ripe fruits have demonstrated significant cytotoxic effect against human cancer cells in recent years (18, 21, 24-25).

Over a long period of time, studies of *vitex agnus castus'* pharmacological effects have been extensive. However, there is a dearth of research examining its effect on sexual hormones, and none at all examining its function in sperm features or the antioxidant enzymes and MDA in the testis. Therefore, the aim of this study is to determe the effect of *vitex agnus castus* methanolic extract on sperm characteristics and antioxidant enzymes and lipid MDA changes in the testis of hypothyroid male rats induced by the antithyroid drug.

Materials and Methods

Animals

Healthy male Sprague-Dawley albino rats were

ISSN: P-1999:6527 E-2707:0603

obtained from the animal house of Faculty of Veterinary Medicine-University of kufa and kept in a strict hygienic environment. They had free access to food and water (26-28).

Ethical Approval

This study was approved by the ethics committee of the Faculty of Veterinary Medicine, University of kufa and conforms to the Guide for the Care and Use of Laboratory Animals.

Animal groups

Total four groups of (200-250 g) male rats were formed containing 10 rats in each group. Groups 2 to 4 were rendered hypothyroidism according to (29) by giving them a water supply containing 0.05% 6-propyl-thiouracil (PTU) for 30 days. The whole experiment period is 30 days:

Group 1: Negative Control (c-negative), saline for 30 days.

Group 2: Positive Control (HYPO (positive)), saline for 30 days.

Group 3: *vitex agnus castus* extract (HYPO+V.A.C), 300 mg/kg B.W given orally by gavage).

Group 4: L-T4 (HYPO+ THYROXIN), 0.1 mg/kg/day intra-peritonellly (31).

Preparation of methanolic extract of *Vitex* agnus castus

The methanolic extract of the Vitex agnus castus was prepared according to (30), the methanolic extract of Vitex's aerial component was made by macerating 25 g of powder in 100 ml of methanol at room temperature for 24 h with 15 min of stirring at the start. After mixing, it was filtered and taken up twice in 50 rotary evaporator methanol. Α (E100) evaporated all filtrates at 65 °C in the same vessel. Finally, the extract was oven-dried for one day at 37 °C and stored at 4 °C in a hermetically sealed flask. Green paste is extracted.

Blood collection, and sample analysis

At the end of the experiment, i.e. 31th day, blood samples from 10 different rats of each group were collected, and serum was isolated from the blood to determine the hormone levels in the serum. Serum levels of triiodothyronine (T3) (mouse/rat ELISA Kit) (Abnova, Taiwan), and thyroxin (T4) and (TSH) (rat ELISA Kit) (MyBioSource, Inc. USA) were determined by colorimetric method according to the manufacturer instructions.

After blood collection, semen was collected from left caudal epididymis was used for general motility, progressive motility, viability, morphology, and sperm count (concentration), whereas the semen which collected from the right caudal epididymis was homogenized in Tris buffer (PH = 7.4) to make 15% (g/ml) homogenate, and 100 μ l of this homogenate was used for measurement of oxidative stress markers (32) MDA, CAT, GPX and SOD levels, all were determined by ELISA kit Elabascience Biotechnology Inc. China.

Statistical analysis

The results are presented in a mean-standarddeviation format (SD), and analysis was performed using ANOVA (version 5). The significance level used was (p < 0.05) (33).

Results and Discussion

Thyroid gland hormonal tests results:

From the first table and figure, it is noted that thyroid hormones showed different the responses according to the effect of the treatments, as it was noted that the HYPO (positive control) caused a significant increase in TSH, but it caused a significant decrease in both T3 and T4, while the treatments of HYPO+ THYROXIN and HYPO+V.A.C it caused a significant decrease in TSH compared to the HYPO (positive control), and a significant increase compared to the negative control but the percentage of the increase did not reach the limit it reached in the HYPO (positive control) HYPO+ treatment.

Issue:2, (2023)

Vol. 16

ISSN: P-1999:6527 E-2707:0603

THYROXIN HYPO+V.A.C and show in both T3 and significant increase T4 compared to the HYPO (positive control). As for the treatment of HYPO+V.A.C, it caused a significant increase in T3 compared to the negative control, but the treatment of HYPO+ THYROXIN had no role in T3 as its value did not differ from the negative control treatment. While a significant decrease in T4 hormone was observed when using thyroxin when compared to negative control, the decrease also increased significantly when using vitex agnus castus.

Antioxidants tests results:

It is noticed from table (2) and figure (2) that there was a significant increase in MDA in the HYPO (positive control) group compared to the negative control treatment, while THYROXIN and V.A.C caused a significant decrease in MDA if compared with the negative control.

As for CAT, a significant decrease in the HYPO (positive control) group compared to the negative control treatment and a significant increase in THYROXIN and V.A.C compared with the HYPO (positive control) group, it is noted that the use of all treatments caused a significant decrease in comparison with the negative control treatment, and the decrease was slight despite its significant in the THYROXIN and V.A.C treatments.

Both THYROXIN and V.A.C caused a significant increase in GPX when compared to the negative control, but the increase was less significant when treated with V.A.C, while HYPO (positive control) had the opposite effect as it caused a significant decrease in GPX when compared to the negative control, the results of SOD followed the same path as GPX, but V.A.C May exceed THYROXIN.

Sperm characteristics analysis results:

It is noticed from the previous five indicators of sperm characteristics in table (3) and figures (3)

and (4) that the HYPO (positive control) treatment caused a significant decrease in all indicators compared to the negative control treatment, while both treatments of HYPO, whether with THYROXIN or V.A.C, caused an increase in all five indicators compared to the negative control treatment and significantly despite the lack of difference between them in terms of impact.

Groups	Т3	T4	TSH
G1	5.26±0.299	7.35±0.381	3.03±0.013
	b	а	с
G2	1.05±0.019	2.07±0.034	7.42±0.157
	с	b	а
G3	5.91±0.416	6.26±0.125	4.03±0.017
	а	с	b
G4	5.14±0.201	6.48±0.272	3.99±0.156
	b	b	b

Table (1): Thyroid hormones (T3 and T4), and TSH levels in the experimental groups. Each letter represents a statistically significant difference between the groups at the ($p\leq0.05$) level.

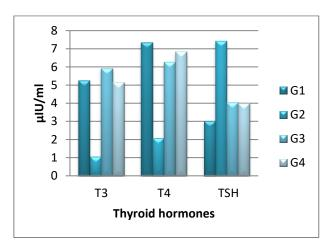

Figure (1): Thyroid hormones (T3 and T4), and TSH levels in the experimental groups.

Vol. 16 Issue:2, (2023)

ISSN: P-1999:6527 E-2707:0603

Table (2): Oxidative stress biomarkers levels in the right testis of the experimental groups.

Groups	MDA (nmol/L)	CAT (U/ml)	GPX (µmol/L)	SOD (ng/mL)
G1	9.03±0.166	562.19±1.93	71.61±0.893	10.19±0.155
	b	а	с	с
G2	16.13±0.721	227.79±4.04	38.14±0.345	4.30±0.215
	а	с	d	d
G3	7.28±0.227	548.87±6.78	77.53±2.02	11.05±0.02
	с	b	b	а
G4	6.91±0.158	544.35±8.7	81.13±1.96a	10.77±0.28
	с	b		b

Each letter represents a statistically significant difference between the groups at the ($p \le 0.05$) level.

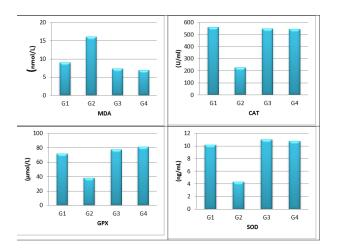

Figure (2): Oxidative stress biomarkers levels in the right testis of the experimental groups

Table (3): Sperm characteristics in the left testis of the experimental groups.

Gro	General	Progress	Viability	Morpholo	Concentrat
ups	Motility	ive		gy	ion
		Motility			
G1	$80.4{\pm}1.1$	80.8±2.	87.86 ± 2.9	92.16±0.7	3960±230.
	4	58	3	1	2
	b	b	b	а	b
~ •			60 4 4 8 6		
G2	41.4±6.8	24.6±5.	60.4±1.76	83.12±0.9	1080±238.
	7	7		3	7
			с		
	с	с		b	с
G3	89.8±1.7	88.2±2.	92.54±1.6	92.62±1.5	7042±467.
	8	38	5	2	2
	а	а	а	а	а
G4	87.8±2.6	87.2±3.	91.46±2.2	91.3±2.07	7080±665.
	8	11	6		7
				а	
	а	а	а		а

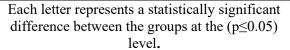

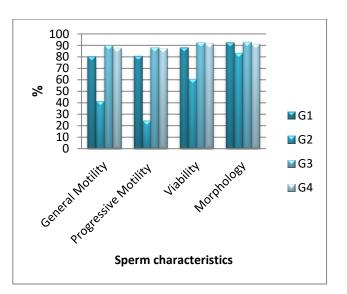

Figure (3): Sperm general motility, progressive motility, viability, and morphology in the left testis of the experimental groups

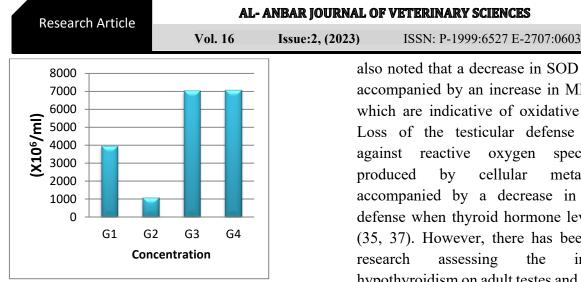

Figure (4): Sperm concentration in the left testis of the experimental groups

Animal studies suggest that thyroid hormone fluctuations impair sexual activity and fertility. The thyroid stimulating hormone (TSH) and thyroxin hormones (T4) and (T3) levels were utilized to diagnose healthy thyroid function in humans as well as animals. Significant decreases in T4 and T3, as well as an increase in the TSH serum level, indicated the induction of hypothyroidism in this investigation. However, the thyroid function was improved by given V.A.C and thyroxin to hypothyroid rats in which the level of T3, T4 and TSH were closer to the control group.

In the present study, the levels of content in testicular tissue homogenate CAT, GPX and SOD were significantly decreased in the HYPO (positive) group, while the level of MDA was significantly increased; this suggests that the antioxidant defenses of the testicular tissue were overwhelmed by oxidative stress. These results agree with those of (34-36) who indicated that hypothyroidism is associated with a drop in CAT and SOD.

Also, Sahoo et al. who administered propylthiuracil 0.05% in the drinking water to induce hypothyroidism in rats reported a substantial drop in SOD and CAT levels after 30 days of administration (37). Choudhury et al. also noted that a decrease in SOD and CAT is accompanied by an increase in MDA, both of which are indicative of oxidative stress (34). Loss of the testicular defense mechanism oxygen species (ROS) metabolism is accompanied by a decrease in antioxidant defense when thyroid hormone levels are low (35, 37). However, there has been a lack of the impact of hypothyroidism on adult testes and highlighting the role that the testicular antioxidant system plays in this condition (37). Reduced forms of oxygen and their reaction products with other molecules are known as reactive oxygen species. The mitochondria are the main biological generator of reactive oxygen species. biological Many components, including unsaturated fatty acids, sulphydryl proteins, and nucleic acids, are susceptible to oxidation by ROS under physiological conditions (38). Most reactive oxygen species in semen come from sperm and a few leukocytes seen in contaminated seminal plasma (39). When ROS levels exceed than anti-oxidant levels in cells, oxidative stress occurs (38).

Vitex agnus-castus L. (VAC) is an essential Verbenaceae plant used in traditional herbal medicine. (40). Premenstrual syndrome, atypical menstrual cycles. amenorrhea, mastodynia, hyperprolactinemia, premenstrual dysphoric disorder, and lactation difficulties are only few of the conditions that this herb is used to treat. (41). Flavonoids, diterpenes, iridoid glycosides, and a volatile oil make up the bulk of its chemical composition. Vitex has shown effectiveness in treating reproductive disorders in some diabetic patients. (42).

It has not yet been determined how exactly Vitex functions. The levels of sex hormones may be controlled by Vitex by pharmacological and physiological processes. The capacity of apigenin to bind to the estrogen receptor makes

ISSN: P-1999:6527 E-2707:0603

it the most potent phytoestrogen. (43). In other hand, Linoleic acid, an estrogenic molecule found in Vitex, can bind to estrogen receptors and activate specific estrogen-inducible genes. (44).

Many different chemical components make up Vitex agnus-castus L., and these include: Flavonoids (orientin, kaempferol, penduletin, luteolin, artemetin, vitexin, and casticin), diterpenoids (vitexlactam, vitexilactone, viteagnusin I, and rotundifuran), and iridoids (agnuside, agnusoside, agnucastosid A/B, and aucubin) and vitexilactone, rolundifuran, ketosteroids, diterpenoids (vitexlactam, vitexilactone, viteagnusin I, and rotundifuran) (45-47) Vitex possesses antioxidant and antiapoptotic activities; vitexilactone isolated from V. agnus-castus decreased caspase-3 and apoptosis marker expression in Sprague-Dawley rats (48).

In order to counteract the ROS-related damage, cells produce many anti-oxidant molecules such as Catalase (CAT), Glutathione Peroxidase (GPX) and Superoxide dismutase (SOD), in the present study, vitex agnus castus extract proved itself as an antioxidant enhancer against the oxidative stress caused by hypothyroidism. It reduced the MDA level in testicular tissue indicating improvement to the oxidative stress. In addition, it maintained the CAT, GPX and SOD levels near their levels in the control group and prevented their exhaustion by the stress of hypothyroidism.

In study, propylthiouracil the present administration significantly decreases general progressive motility, motility, viability, morphology, and sperm count as a result to the induction of hypothyroidism. These findings were concomitant with many other studies focused on the impact of hypothyroidism in sperm characteristics in general. The sperm of hypothyroid patients exhibited a marked reduction in their progressive motility (49). Scientists reported that both the number of sperm and their ability to move around were drastically reduced in those with hypothyroidism (34, 36, 50-54), and a rise in the number of dead sperms (34-36, 50, 53). Men with hypothyroidism also had poorer sperm motility, but not considerably less than controls (54).

However, researchers (55, 4), proposed that thyroid hormones were hypothesized to influence sperm morphology and motility. Reproductive impairment may result from an inadequate supply of thyroid hormones, which may change the size and amount of sperm in the testes (56). Reduced antioxidant defense mechanisms against free radicals produced by normal cellular metabolism are linked to hypothyroidism (35, 37). A rise in cell death and dysfunction are due to free radical buildup (57) High levels of polyunsaturated fatty acids, such as docosahexaenoic acid, in the sperm plasma membrane are easily damaged by reactive oxygen species, reducing the tail's flexibility and motility (39). Reduced production of ATP, the fuel for sperm movement, is another consequence of ROS (58).

On the other hand, a significant elevation of MDA level in the hypothyroid group. This finding corroborated the findings of other researchers who found that oxidative stress and lipid peroxidation caused by free radical accumulation contributed to cellular damage and testicular dysfunction in hypothyroidism, as evidenced by a decrease in sperm count and an increase in the proportion of immotile sperm (53). Romano et al., 2017 also reported that a low level of thyroid hormone has been shown to decrease sperm viability (49). An imbalance between elevated oxidative stress (from sources peroxidation) like lipid and weakened antioxidant defenses (from enzymes like catalase and superoxide dismutase) may be to

ISSN: P-1999:6527 E-2707:0603

blame for declining sperm vitality (34, 37). Krassas et al., 2008 indicated that sexual dysfunction and/or morphological testicular deterioration are common side effects of thyroid disease (11). It was determined that sperm morphology was the only criterion significantly influenced by hypothyroidism in men, and that hypothyroidism had a negative effect (10).

In the present study, the increased prevalence of sperm with morphological abnormalities in persons with an altered thyroid state may be due to the effect of thyroid hormones on the cytoskeleton Most research of sperm. corroborates to suggest that male hypothyroid individuals have defects in sperm morphology, these abnormalities resolve or regulate when euthyroidism is restored (10). Previous studies showed that changes in thyroid hormone levels negatively affected mitochondrial GSH regulation, antioxidant defense, and their relative contribution to adult rat testes (59). After supplementation with vitex agnus castus extract, however, a statistically significant enhancement was observed in each of the five indicators of sperm qualities that were the subject of this investigation. This may help failure verify the hypothesized of the antioxidant the system in testes of propylthiouracil-treated rats and the essential antioxidant role of the methanolic extract of vitex agnus castus in counteracting the toxic effects of propylthiouracil on sperm.

Conclusions

According to the information that was gathered, we can conclude that *vitex agnus castus* methanolic extract act as an antioxidant, and can ameliorate the toxic effects of hypothyroidism on sperm count, general motility, progressive motility, viability, and morphology in adult male rats. In addition to its ameliorative effect on the thyroid gland and thyroid hormones which in turn enhances testicular function. Furthermore, it can correct antioxidant values in the testes that are affected by the oxidative stress on testicular tissues as a pathway for propylthiouracil induction of its harmful effect.

Acknowledgements

The authors would like to acknowledge the support of Prof. Dr. Ali Faruq Kasim in the statistical analysis and express their gratitude to him for his time and effort.

Conflict of interest

The authors declare no conflict of interest.

References

- Kaplan EL. Thyroid and parathyroid. In: Schwartz, S.I.; Shires, G.T.; Spencer, F.C. Storer, E.H. (Eds.). Principles of surgery, 4th edn., McGraw-Hill, New York: 1984; 1545-1635.
- Kumar A, Shekhar S, Dhole B. Thyroid and male reproduction. Indian Journal of Endocrinology and Metabolism, 2014; 18, 23–31. https://doi.org/10.4103/2230-8210.126523
- Wagner MS, Wajner SM, Mala AL. Is there a role for thyroid hormone on spermatogenesis? Microsc Res Tech. 2009; 72: 796-808.
- La Vignera S, Vita R. Thyroid dysfunction and semen quality. Int J Immunopathol Pharmacol 2018; 32: 1-5.
- Billings HJ., Viguie C, Karsch FJ, Goodman RL, Connors JM, Anderson GM. Temporal requirements of thyroid

Issue:2, (2023) ISSN: P-1999:6527 E-2707:0603

hormones for seasonal changes in LH secretion. Endocrinology, 2002; 143 (7): 2618-2625.

Vol. 16

- Jahnke GD, Choksi NY, Moore JA, Shelby MD. Thyroid toxicants: Assessing reproductive health effects. Environ. Health Perspect, 2004; 112: 363-368.
- Jannini EA, Ulisse S, D' Armiento M. Thyroid hormone and male gonadal function. Endocrine Reviews, 1995; 16(4): 443-459.
- Krassas GE, Pontikides N. Male reproductive function in relation with thyroid alterations. Clin Endocrinol Metab. 2004; 18:183-95.
- Krassas GE, Pontikides N, Deligianni V, Miras KA. prospective controlled study of the impact of hyperthyroidism on reproductive function in males. J Clin Endocrinol Metab., 2002;87:3667-71.
- 10. Krassas GE, Poppe K, Glinoer D. Thyroid function and human reproductive health. Endocr Rev, 2010; 31(5), 702-55. https:// doi.org/10.1210/er.2009-0041
- 11. Krassas GE., Papadopoulou F, Tziomalos K, Zeginiadou T, Pontikides N. Hypothyroidism has an adverse effect on human spermatogenesis: a prospective, controlled study. Thyroid., 2008; 1,18(12),1255-1259. https://doi. org/10.1089/thy.2008.0257 PMID: 19012472
- 12. Naseem Z, Iqbal MA, Ahmad S, et al. Inflammatory markers as prognosticators of cardiovascular dysfunction in hypothyroid patients. J Biol Regul Homeost Agents., 2019; 33(6): 1891–1895, doi: 10.23812/19-334-L, indexed in Pubmed: 31823594.
- 13. Kamel A, Hamouli-Said Z. Neonatal exposure to T3 disrupts male

reproductive functions by altering redox homeostasis in immature testis of rats. Andrologia., 2018; 50(9): e13082, doi: 10.1111/and.13082, indexed in Pubmed: 29968296.

- 14. Krysiak R, Szkróbka W, Okopień B. The impact of testosterone on metformin action on hypothalamicpituitary-thyroid axis activity in men: a pilot study. J Clin Pharmacol., 2020; 60(2): 164–171, doi: 10.1002/jcph.1507, indexed in Pubmed: 31389032.
- 15. Krassas GE, Markou KB. The impact of thyroid diseases starting from birth on reproductive function. Hormones (Athens)., 2019; 18(4): 365–381, doi: 10.1007/s42000-019-00156-y, indexed in Pubmed: 31734887.
- 16. Hofstee P, McKeating DR, Bartho LA, et al. Maternal selenium deficiency in mice alters offspring glucose metabolism and thyroid status in a sexually dimorphic manner. Nutrients., 2020; 12(1): 267. doi: 10.3390/nu12010267, indexed in Pubmed: 31968625.
- 17. El Hassani RA, Buffet C, Leboulleux S, et al. Oxidative stress in thyroid carcinomas: biological and clinical significance. Endocr Relat Cancer., 2019; 26(3): R131–R143, doi:10.1530/ERC-18-0476, indexed in Pubmed: 30615595.
- Meena AK, Singh U, Yadav AK, Singh B, Rao M. Pharmacological and phytochemical evidences for the extracts from plants of the genus Vitex-a review. International Journal of Pharmaceutical and Clinical Research, 2010; 2(1), 01-09.
- 19. Arokiyaraj S, Perinbam K, Agastian P, Kumar RM. Phytochemical analysis and antibacterial activity of Vitex

Research Article	AL- ANBAR JOURNAL OF VETERINARY SCIENCES					
	Vol. 16	Issue:2, (2023)	ISSN: P-1999:6527 E-2707:0603			
agnus-castus. Inte Green Pharmacy, Bachrach ZY. Co medicinal plants and therapy. Act Naissensis, 2012; Ohyama K, Ak Yamakawa T. apoptotic inducib	2009; 3, 162-164 intribution of self for cancer preve a Facultatis Me 29(3), 117-123. taike T, Hirobe Cytotoxicity ility of Vitex ag	4. ected ntion dicae e C, and gnus-	 27. Al-Sharafi NMN, Kasim SF, Hamzah FZ. Ameliorative role of PTU and rosemary leaves extract in male rats with hyperthyroidism. EurAsian Journal of BioSciences. 2020; 14, 2353-2359. 28. Hamzah FZ, Al-Sharafi NMN, Kasim SF. Effect of aqueous rosemary extract on some sexual hormones in male rats with high thyroxine level. Iraqi Journal of Veterinary Sciences, 2021; Vol. 			
castus fruit extract in cultured human			35(2): 369-373			

29. Mishra P, Paital B, Jena S, Swain SS, Kumar S, Yadav MK, Chainy GBN, Samanta L. Possible activation of NRF2 by Vitamin E/Curcumin against altered thyroid hormone induced oxidative stress via NFkB/AKT/mTOR/KEAP1 signalling in rat heart. Sci Rep, 2019; 9, 7408-7423.

https://doi.org/10.1038/s41598-019-43320-5 https://doi.org/.

- 30. Berrani A, Lrhorfi LA, Larbi OM, El Hessni A, Zouarhi M, Erahali D, Bengueddour R. Hypoglycemic Effect of Vitex agnus castus Extract in Diabetic Rats Induced by Streptozotocin. Phytothérapie., 2018; 16(S1):S40-S47. https://doi.org/10.3166/phyto-2018-0034
- 31. Singh S, Panda V, Sudhamani S, Dande P. Protective effect of a polyherbal bioactive fraction in propylthiouracilinduced thyroid toxicity in rats by modulation of hypothalamicthe hypothalamicpituitary-thyroid and pituitary-adrenal axes. Toxicol. Rep., 730-742. 2020: 7, https://doi.org/10.1016/j.toxrep.2020.0 6.002.
- 32. François Xavier KN, Patrick Brice DD, Modeste WN, Esther N, Albert K, Pierre K, Pierre W. Preventive effects of Aframomum melegueta extracts on the reproductive complications of

- 20. I r 2
- 21.0 З normal and cancer cells and effect on growth. Biological and Pharmaceutical Bulletin, 2003; 26(1), 10-18.
- 22. Stojković D, Soković M, Glamočlija J, Džamić A, Ćirić A, Ristić M, Grubišić D. Chemical composition and antimicrobial activity of Vitex agnuscastus L. fruits and leaves essential oils. Food Chemistry, 2011; 128, 1017-1022.
- 23. Kuruüzüm-Uz A, Ströch K, Demirezer LÖ, Zeeck A. Glucosides from Vitex agnus-castus. Phytochemistry, 2003; 63, 959-964.
- 24. Imai M, Kikuchi H, Denda T, Ohyama K, Hirobe C, Toyoda H. Cytotoxic effects of flavonoids against a human colon cancer derived cell line, COLO 201: a potential natural anti-cancer substance. Cancer Letters, 2009; 276, 74-80.
- 25. Imai M, Yuan B, Kikuchi H, Saito M, Ohyama K, Hirobe C, Oshima T, Hosoya T, Morita H, Toyoda H. Growth inhibition of a human colon carcinoma cell, COLO 201, by a natural product, Vitex agnus-castus fruits extract, in vivo and in vitro. Advances in Biological Chemistry, 2012; 2, 20.
- 26. Kasim SF, Hamzah FZ, Al-Sharafi NMN. Ameliorative effect of rosemary leaves extract on thyroid gland function in hyperthyroid male albino rats. Biochem. Cell. Arch. 2020; Vol. 20, No. 1, pp. 1241-1246. DOI : 10.35124/bca.2020.20.1.1241

Issue:2, (2023) ISSN: P-1999:6527 E-2707:0603

propylthiouracil-induced

hypothyroidism in male rat. Andrologia. 2019 Aug;51(7):e13306. doi: 10.1111/and.13306. Epub 2019 May 10. PMID: 31074045.

Vol. 16

- 33. Statistical Packages for the Social Sciences (SPSS). Statistical software for windows version 19.0 Microsoft. 2010 SPSS, Chicago, Illinois, USA. https://stagenew294.weebly.com/spss-19-0-software.html
- 34. Choudhury S, Chainy GB, Mishro MM. Experimentally induced hypo- and hyper-thyroidism influence on the antioxidant defence system in adult rat testis. Andrologia, 2003; 35(3):131-40.
- 35. Zamoner A, Barreto KP, Filho DW, Sell F, Woehl VM, Guma FCR, Silva FRMB. Propylthiouracil-induced congenital hypothyroidism upregulates vimentin phosphorylation and depletes antioxidant defenses in immature rat testis. Journal of Molecular Endocrinology, 2008; 40, 125–135. https://doi.org/10.1677/JME-07-0089
- 36. El-Kashlan AM, Nooh MM, Hassan WA, Rizk SM. Therapeutic potential of date palm pollen for testicular dysfunction induced by thyroid disorders in male rats. PLoS ONE, 2015; 10(10),e0139493. https ://doi.org/10.1371/journ al.pone.0139493
- 37. Sahoo DK, Roy A, Bhanja S, Chainy GB. Hypothyroidism impairs antioxidant defense system and testicular physiology during development and maturation. General and Comparative Endocrinology, 2008; 156(1): 63–70.
- Ochsendorf FR. Infections in the male genital tract and reactive oxygen species. Hum Reprod Update, 1999; 5:399-420.

- Tremellen K. Oxidative stress and male infertility-A clinical perspective. Hum Reprod Update, 2008; 14:243-58.
- 40. Rani A, Sharma A. The genus Vitex: A review. Pharmacogn Rev 2013; 7: 188–98.
- Niroumand MC, Heydarpour F, Farzaei MH. Pharmacological and therapeutic effects of Vitex agnus-castus L.: A review. Phcog Rev 2018; 12: 103-14.
- 42. Jarry H, Spengler B, Porzel A, Schmidt J, Wuttke W, Christoffel V, et al. Evidence for estrogen receptor beta-selective activity of Vitex agnus-castus and isolated flavones. Planta Med 2003; 69: 945-7.
- 43. Liu J, Burdette JE, Sun Y, Deng S, Schlecht SM, Zheng W, et al. Isolation of linoleic acid as an estrogenic compound from the fruits of Vitex agnus-castus L (chaste-berry) Phytomedicine, 2004; 11: 18-23.
- 44. Soleymanzadeh F, Mahmoodi M, Shahidi S. Effect of Vitex Agnus-Castus Ethanolic Extract on Sex Hormones in Streptozotocin-Induced Diabetic Rats. J Fam Reprod Health 2020; 14(2): 102-5.
- 45. Kırmızıbekmez H, Demir D. Iridoid Glycosides and Phenolic Compounds from the Flowers of Vitex agnus-castus. Helv. Chim. Acta 2016, 99, 518–522.
- 46. Raji'c M, Molnar M, Bili'c M, Joki'c S. The impact of extraction methods on isolation of pharmacologically active compounds from Vitex agnus-castus-a review. Int. J. Pharm. Res. Allied Sci. 2016, 5, 15–21.
- 47. Zahid H, Rizwani GH, Ishaqe S. Phytopharmacological review on Vitex agnus-castus: A potential medicinal plant. Chin. Herb. Med. 2016, 8, 24–29.
- 48. Deniz GY, Laloglu E, Altun S, Yi [~]git N, Gezer A. Antioxidant and antiapoptotic effects of vitexilactone on

Vol. 16 Issue:2, (2023)

ISSN: P-1999:6527 E-2707:0603

cisplatin-induced nephrotoxicity in rats. Biotech. Histochem. 2020, 1–8.

- 49. Romano RM, Gomes SN, Cardoso NC, et al. New insights for male infertility revealed by alterations in spermatic function and differential testicular expression of thyroid-related genes. Endocrine, 2017; 55(2): 607-617.
- 50. Issa NM, El-Sherif NM. Effect of Ginseng on the Testis of Subclinical Hypothyroidism Model in Adult Male Albino Rat. Austin J Anat, 2017; 4: 2-8.
- 51. Hegazy AA, Morsy MM, Moawad RS, Gehad YY. 'Effect of Experimentally Induced Hypothyroidism on Structure of Adult Albino Rats' Testes and Possible Protective Role of Lcarnitine', Zagazig University Medical Journal, 2018; 24(8), pp. 41-55. doi: 10.21608/zumj.2018.192417
- 52. Ibrahim AA, Mohammed NA, Eid KA, Abomughaid MM, Abdelazim AM, Aboregela AM. Hypothyroidism: morphological and metabolic changes in the testis of adult albino rat and the amelioration by alpha-lipoic acid. Folia morphologica, 2021; 80(2), 352–362. https://doi.org/10.5603/FM.a2020.0071
- 53. Bahr HI, Ibrahim AE. Phytopreventive effect of Salvia officinalis L. on infertiliy induced by hypothyroidism in male albino rats. International journal of scientific research, 2015; 4, 197-200.
- 54. Trummer H, Ramschak-Schwarzer S, Haas J, Habermann H, Pummer K, Leb G. Thyroid hormones and thyroid antibodies in infertile males. Fertil Steril, 2001; 76:254-7.
- 55. Jiang J–Y, Umezu, M, Sato E. Characteristics of infertility and the improvement of fertility by thyroxin treatment in adult male hypothyroid rdw rats. Biol. Reprod., 2000; 63: 1637-1641.

- 56. Hadley ME. Endocrinology. Prentice-Hall, Inc. New Jersey, 1992; U.S.A.
- 57. Kücükakin B, Gögenur I, Reiter RJ, Rosenberg J. Oxidative stress in relation to surgery: is there a role for the antioxidant melatonin? J Surg Res., 2009; 152: 338–47.
- 58. De Lamirande E, Gagnoc C. Reactive oxygen species and human spermatozoa. II Depletion of adenosine triphosphate plays an important role in the inhibition of sperm motility. Journal of andrology, 1992; 13(5):379-386.
- 59. Asadi N, Bahmani M, Kheradmand A, et al. The impact of oxidative stress on testicular function and the role of antioxidants in improving it: a review. J Clin Diagn Res., 2017; 11(5): IE01– IE05, doi: 10.7860/JCDR/2017/23927.9886,

indexed in Pubmed: 28658802.