

# **Histological Structure of the integument in**

## ***Mystus pelusius (Solander)***

**Hussain A.M.Dauod , Rana A.Al-Aameri**

**and Gazwa D. Al-Nakeeb\***

**Department of Biology , College of Education**

**(Ibn AL- Haitham)**

**Adhamia , Baghdad – Iraq**

**\* Department of Biology , College of Science for Women**

**AL- Jadria , Baghdad – Iraq**

## Abstract

The histological structure of the integument in *Mystus pelusius* have been investigated. The study based on the micro- anatomical investigation of the skin fragments taken from nine specific regions of the body.

The results of the present study revealed that the integument comprise three principal layers, represented by the epidermis, the dermis (corium) and the subcutis. The epidermis may further be divided into the outer most epithelial layer (coverage), the middle layer and the basal layer (stratum germinativum) .The thickness of the epidermis in the investigated fish varies to a great extend (50-250  $\mu\text{m}$ ).

The dermis of *M. pelusius* is consisting of a relatively thin upper layer of loose vascular connective tissue called the stratum laxam and a thic lower compact layer called stratum compactum. The thickness of the dermis showed a great exterd (25-250  $\mu\text{m}$ ).

The subcutis is the inner most and almost the thinnest layer of the skin. It shows some empty spaces which are occupied by fat cells. The thickness of the subcutis layer in *M. pelusius* is ranged from 38  $\mu\text{m}$  to 175  $\mu\text{m}$ .

## التركيب النسيجي للجلد في سمكة ابو الزمير

### *Mystus pelusius* ( Solander)

حسين عبد المنعم داود ، رنا علاء العامري وغزوة درويش النقيب \*

قسم علوم الحياة ، كلية التربية ( ابن الهيثم )

الاعظمية ، بغداد - العراق

\*قسم علوم الحياة ، كلية العلوم للبنات

الجادرية ، بغداد - العراق

#### الملخص

تم دراسة التركيب النسيجي للجلد في سمكة ابو الزمير *Mystus pelusius* . استندت الدراسة الى بحث التشريح الدقيق لقطع من الجلد في تسع مناطق خاصة بالجسم . اوضحت النتائج ان الجلد يتكون من ثلاث طبقات اساسية ممثلة بالبشرة والادمة والطبقة تحت الجلدية . والبشرة قد تقسم الى طبقة خارجية ظهارية مغطية وطبقة وسطى وثالثة قاعدية ( طبقة مولدة ) اظهر سمك البشرة في السمكة المدروسة تبايناً كبيراً في مدى السمك (50-250 مايكروميتر) . الادمة هي الاخرى تتكون من طبقة علوية نحيفة نسبياً من نسيج ضام مفكك وعائي تدعى بالطبقة المنحلة ( المفككة ) ، واخرى سفلية سمكية مكتنزة تدعى بالطبقة المتراسة ، وسمك الادمة اظهر ايضاً مدى واسع في سمكة (25-250 مايكروميتر) . الطبقة تحت الجلدية وهي الداخلية تكون انحف الطبقات وهي تظهر فسخ مشغولة بخلايا دهنية ، وهي اسوة بالطبقات الاخرى تظهر تبايناً في السمك (38-175 مايكروميتر) .

## Introduction

The integument is one of the largest organs of the body, making up some 15% of the human body weight(1). The different layers of the integument form some of the most varied structures found within vertebrates , as they are producing several structures which are representing the integument derivatives(1,2,3) .

A review of the literature shows that quite extensive work has been done on the integument of different species of fishes(4,7,8,9,10,11) The present paper report part of an extensive study which has been carried out in an attempt to study the histological structure of the integument of different Iraqi freshwater fishes. One of the major drawbacks with the current investigation the almost lack of scientific data about the histological structure of the integument of the Iraqi freshwater fishes with the exception of the preliminary data reported by Jasim and AL-Daham(12) and Hamed(13).

## Materials and Methods

The specimens of *M. pelusius* for this study were collected from

the central marshes near AL-chebaesh city at Thiqar province.

Integument fragments of about 1×1 cm were cut from nine regions of the body, (regions listed in table 1) and fixed in 10% formalin. Ethyl alcohol was used as a dehydrating agent. Paraffin sections were cut at 6 µm and were stained by Harris haematoxylin and counter stained with eosin (H & E) .Periodic Acid Schiff (PAS) was also used to recognized the basement membrane. Masson Trichram stain (MTC) was also used to differentiat the different structures and layers of the integument of the fish under investigation. All the above materials prepared and used according to Humason,(14) and Bancroft and Stevens(15).

## Results

The integument of *M. pelusius* comprises three main layers- the epidermis, the dermis (corium) and the subcutis. The epidermis and the dermis are separated by a basement membrane which follows the depressions and elevations of the upper surface of the dermis (Figure 1).



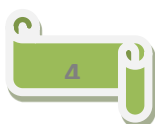

The epidermis of *M. pelusius* may further be divided into three layers. These were the outermost epithelial layer, the middle layer and the basal layer (germinativum layer). The thickness of the epidermis of *M. pelusius* varies to a great extent ( Table 1).

The stratum germinativum layer is composed of a single layer of cuboidal cell. Each such cell is provided with oval or spherical nucleus placed in the center of the cell. The cuboidal cells layer situated just above the basement membrane (Figure 1).

In between the cuboidal cells found small oval or round lymphatic spaces which contain lymphocytes with deeply stained nuclei. The middle layer of the epidermis is composed elongated epithelial cells with oval or spherical nuclei. In between these elongated cell found many mucous and club cells which are differ in their number in different integument regions of the body and they have differ measurement in their length and width. The club cells appeared with single centrally placed nucleus or two, sometime three and rarely four and the cytoplasm appear homogenous in routine stain (H&E) (Figures 2,3,4).

The outermost layer is composed of rather flattened cells arranged in two to six layers ( upper and lower lips, 3-6 layers ; head, 2-4 layers; dorsal surface, 2-4 layers; ventral surface, 3-5 layers; at lateral line within the trunk region 3-5, layers; caudal peduncle 5-6, layers and caudal and pectoral fins, 2-3 layers ). Goblet cells which are opened to the surface of the body represented clearly in this layer of epidermis (Figure 5).

The dermis consists of relatively thick outer loose connective tissue layer (stratum laxum). The loose connective tissue layer situated below the basement membrane is richly supplied with blood capillaries (Figure 4).

The second or deep layer of epidermis is relatively thin layer and is characterized by the presence of coarse compactly arranged bundles of collagen fibers. The thickness of dermis in *M. pelusius* varies to great extend (25-250  $\mu\text{m}$ ).

Histological examination showed that there are number of dermal papillae, which are penetrate deep into the epidermis. These papillae are usually straight and cylindrical in shape and do not break through the basement membrane and the germinal layer

of the epidermis. Dermal papillae appear above the dermal stalk and they are richly supplied with nerves and blood capillaries and lie freely in the epidermis ( Figures 2,4). Pigment cells are also found in these papillae.

Taste buds are pear shaped structures found either singly or in groups of two or three situated in certain specialized area of epidermis above the supported dermal papilla. The taste bud formed basal cells, sensory hair cells & supporting cells ( Figure 2 &4).

The subcutis layer is bind the stratum compactum with undelying muscle bundles.It is richly supplied by nerves and blood vessels (Figure 6). The sub cutis layer is also varies in its thickness (38-175  $\mu\text{m}$ )

Sections of the integument at lateral line system within the trunk region showed that the trunk canal of lateral line situated in stratum laxum of the dermis. It's opening surrounded by regular dense connective tissue and lined by stratified squamous epithelium. The trunk canal surrounded by white fibrous cartilage (Figures 6 and 7). The neuromast situated deeply in the canal and appear oval in its

shape. It is formed from two parts, the first consist of two rows of cells (Sensory hair cells and supporting cells). The second part of the neuromast represented by cupula (Figures 8 and 9).

## Discussion

The integument of *M. pelusius* comprise three principal layers which are the epidermis, the dermis and the subcutis. The subcutis is present in all fishes except in *Amia calva* (16,17,18,19). Liem(20) and Mittal and Munshi (4,21), have recognized the subcutis as one of principal layers of the integument in different fish species.

Mittal and Munshi(4) stated that the presence of lymphatic spaces in the stratum germinativum of the epidermis in teleostean fishes is interested, as they supply nutrition to the stratum germinativum for cell proliferation and protect the epidermis from microorganism or foreign protein. The appearance of a large number of lymphocytes indicate the pathological condition(4). Results of the present study showed few lymphatic spaces with lymphocytes within the stratum germinativum layer. It is not unexpected as the

fish collected from relatively clean water.

Review of the literature declare that the epidermis of fishes is usually equipped with various types of unicellular glands which secrete a slippery, gluey viscous substance that keeps the body of the fish slimy. These literature described the different types of slime cells in the epidermis of various fishes, these were : (a) beaker-shaped or flask-shaped cells ( Becherzellen), (b) club cells (Kolbenzellen or Kolbenformige gebilde), and (c) sacciform cells (Sack formige seröse drüsen ) (4,22,23) . The slime cells found in the epidermis of *M. pelusius* are of various shapes and sizes. They were represented by small goblet cells situated in the outermost layer of the epidermis; mucous cells which are larger in their sizes and concentrated in the middle layer of the epidermis and the third type is club cells which are appeared clearly in the middle layer of the epidermis.

In the dermis of the fish under investigation two distinct layers, the stratum laxum and the stratum compactum may be distinguished. The first is formed from loose connective tissue situated below

the basement membrane and it is richly supplied with blood capillaries. The second is formed from compactly arranged bundles of collagen fibers. In the present study the results dealing with the histological structures of the dermis agree with the results reported by several researcher in different species of fishes (4,13,17,18,21,24,25, inter alia).

Examination of the dermis layers in investigated fish showed that there are numbers of dermal papillae which are straight and cylindrical in their shaped and are penetrate deep into the epidermis. They are richly supplied with nerves & blood capillaries and lie freely in the epidermis. This result agree with the data reported by several workers such as Mittal & Munshi(4), who are worked on *Heteropneustes fossilis* , *Amphipnous cuchia* and *Mastacembelus punctatus* ; Hamed (13) and AL- Nakeeb (30), who were working on different Iraqi fish species.

Results of the presents study showed that there are numbers of taste buds in the epidermis of *M. pelusius* in different regions of the body. Each taste bud formed from sensory hair cells, supporting cells & basal cells. This result supported

by the foundation of Lance(26); Hamed(13) and AL- Nakeeb(30).

Results of the presents study showed that the trunk canal of lateral line system situated in stratum laxum of dermis and it is surrounded by white fibrous cartilage(5,30).

The neuromast situated deeply in the canal and appear oval in its shape. The canal neuromasts consist of two main portions (a) the first represented as a cellular

portion which composed of two types of cells (hair sensory cells and supporting cells ) and (b) the second represented as cupula which embedded in canal cavity. Such results agree with the results obtained by several researchers(27,28,29,30).





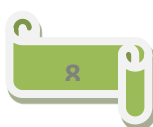

## References

- 1) Kardong, K.V.(1998).Vertebrates comparative anatomy, function and evolution. 2<sup>nd</sup> ed . W.C.B. Mc Graw-Hill, New York. 747pp.
- 2) Kent, G.C. and Carr, R.K.(2001).Comparative anatomy of the vertebrates. 9<sup>th</sup> ed. Mc Graw-Hill, New York, XVII + 524 pp.
- 3) Gali,M.A. and Dauod, H.A.M.(2002).Comparative anatomy of chordates. Baghdad Univ. Press,628 pp.(In Arabic).
- 4) Mittal, A.K. and Munshi,J.S.D.(1971).A comparative study of the structure of skin of certain air- breathing fresh-water teleosts.J.Zool., Lond. 163:515-532.
- 5) Harder, W. (1975). Anatomy of fish. E. Schweizerbarts Che Verlagsbub chandlung (Nageleu obermiller) Stuttgart : 410-432.
- 6) Naresh,M.D.;Arumugan,V. and Sanyeevi, R.(1997). Mechanical behavior of shark skin. J.Bio. Sci., 22(4):431-437.
- 7) Mittal,A.K. and Agarwal, S.K.(1977).Histochemistry of the unicellular glands in relation to their physiological significance in the epidermis of *Monopterus couchia* (Synbranchiformis, Pisces).J.Zool.,Lond., 182:429-439.
- 8) Park,J-Y.(2002). Structure of the skin of an air-breathing mudskipper *Periophthalmus magnuspinnatus* . J. Fish .Biol., 60(6):1543-1550.
- 9) Park,J.-Y.; Lee, Y.-J.; Kim, I.S. and Kim, S.Y.(2003a). Morphological and cytochemical study on the skin of Korean eelgoby,*Odonatamblyopus lacepedii* (Pisces , Gobiidae), Kor.J. Biol.Sci., 7: 43-47.
- 10) Park,J.-Y.;Lee, Y.-J.;Kim,I.S. and Kim,S.Y.(2003b) A comparative study of the regional epidermis of an amphibious mudskipper fish, *Boleophthalmus pectinirostris* (Pices, Gobiidae).Folia Zool., 52(4):431-440.
- 11) Guellec,D.L.; Morvan- Dubois, G. and Sire, J.Y. (2004). Skin development in bony fish with particular emphasis on collagen deposition in the dermis of the Zebra fish ( *Danio rerio*) . In t .J.Dev. Biol., 84:217-231.



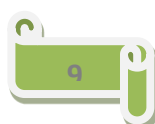

- 12) Jasim,B.M. and AL-Daham, N.K.(1996).A morphological and histo logical study of the skin in *Mystus pelusius* (Solander).Basrah J.Agr. Sci., 9(2):62-73(In Arabic).
- 13) Hamed, A.K.(1998).Embryonic development of the skin in *Barbus sharpeyi* Günther and *Silurus triostegus* Heckel. Ph.D. Thesis, College of Education (Ibn AL-Haitham ). 141pp. (In Arabic).
- 14) Humason,G.L.(1979). Animal tissue techniques.4<sup>th</sup> ed. Freeman Publishers, San Franciscoi xiii + 661.
- 15) Bancroft,J.D.and Stevens, A.(1986). Theory and practice of histopathological technigues,2<sup>nd</sup> ed. Churchill Livingstone , London:xiv+662pp.
- 16) Rabl,H.(1931).Integument der anamnier. In Blok goppert Kallius, bulb osch : Handb. Verg.Anat., 1:271-374 (Cited by Mittal & Munshi, 1971).
- 17) Jakubowski,M.(1960 a). The structure and vascularization of the skin of the leather carp(*Cyprinus carpio* L. var *unda*) and flounder (*Pleuronectes flesus* luscus Pall.). Acta boil. Cracov.(Zool.),3:139- 162.
- 18) Jakubowski, M.(1960 b). The structure and vascularization of the skin of the eel ( *Anguilla anguilla* L.) and the viviparous blenny (*Zoarces viviparous* L.). Acta boil. Cracov. (Zool.),3: 1-22.
- 19) Szabo, T.(1965).Sense organs of the lateral line system in some electric fish of the Gymnotidea, Mormeyridea and Gymnarchidea. J. Morphol., 177:229-250.
- 20) Liem,K.F.(1967). Function morphology of the integumentary, respiratory and digestive systems of the branchoid fish *Monopterus albus* . Copeia 1967:375-388.
- 21) Mittal, A.K. and Munshi,J.S.(1970).Structure of the integument of a fresh water teleost,*Bagarius bagarius* (Ham.)(Sisoridae, Pisces ). J.Morph. 130:3-10.
- 22) Schulze, M.(1861).Die Kolben Formigen gebilde in der haut von petromyzon und ihr verhalton in polarisier tenlichte. Arc. Anat. Physiol., 1861:228-247 (Cited by Mittal of Munshi, 1971).

- 23) Studincka, F.K.(1906).Drusenzellen and cuticlargebilde der epidermis von lepodogaster, Anat. Anz., 29:132-144.(Cited by Mittal of Munshi, 1971).
- 24) Jakubowski,M.(1959). The structure and vascularization of the skin of the stone-loach(*Nemachilus barbatulus* L.) and burbot (*Lota lota* L.). Acta boil. Cracov. (Zool.),2:129-149.
- 25) Mittal, A.K. and Banerjee, T.K.(1974). Structure and keratinization of the skin of a fresh water telecast *Notopterus notopterus* (Notopteridae, pisces). J.Zool., Land. 174:341-355.
- 26) Lance, T.Y.(2003).Atlas of fathead minnow normal histology. Univ. Maryland, skin Res. And Eds. Center :1-35 pp.
- 27) Northeutt,R.G.(1989). The phylogenetic distribution and innervation of craniate mecanoreceptive lateral lines: In " The mechanosensory lateral line – neurobiology and evolution .Ed. Coombs, S.; Gorner,P. and Munz, H.). Springer Verlage , New York : 17-78.
- 28) Song, J.; Yan, H.Y. and Popper, A.N. (1995).Damage and recovery of hair cells in fish canal,neuromasts after gentamicin exposure. Hear. Res., 91:63-71.
- 29) Cernuda-Cernuda, R. and Garcia- Fernandez, J.M. (1996). Structural diversity of the ordinary and specialized lateral line organs. Microscop. Res. Techn., 34:302-312.
- 30) AL-Nakeeb, G.D. (2002). Morphological description and histological structure of lateral line system in silurid fish (*Silurus triostegus*\_Heckel ) and cyprinid fish (*Barbus sharpeyi* Günther).Ph.D. Thesis , College of Education (Ibn AL-Haitham): 142, ( In Arabic)

**Table (1): The thickness of the epidermis, dermis and subcutis in *M. pelusius* at different region of the body.**

Region	Range and mean ( - )/ $\mu\text{m}$		
	Epidermis	Dermis	Subcutis
Upper Lip	125 ( <u>172</u> ) 213	75 ( <u>117.5</u> ) 175	Undifferentiated
Lower Lip	100 ( <u>168.8</u> ) 250	50 ( <u>106</u> ) 150	Undifferentiated
Head	100 ( <u>134.4</u> ) 175	150 ( <u>193.7</u> ) 250	50 ( <u>61</u> ) 75
Dorsal surface	100 ( <u>134.3</u> ) 163	88 ( <u>102.5</u> ) 130	50 ( <u>77</u> ) 100
Ventral surface	125 ( <u>153.7</u> ) 175	125 ( <u>192</u> ) 250	55 ( <u>94</u> ) 150
A lateral line	113 ( <u>153</u> ) 188	130 ( <u>182.5</u> ) 250	38 ( <u>84</u> ) 175
Caudal peduncle	100 ( <u>134.4</u> ) 175	138 ( <u>156.3</u> ) 175	50 ( <u>75</u> ) <u>100</u>
Caudal fin	88 ( <u>128</u> ) 163	25 ( <u>44</u> ) 63	Undifferentiated
Pectoral fin	50 ( <u>66.4</u> ) 88	25 ( <u>47</u> ) 75	Undifferentiated

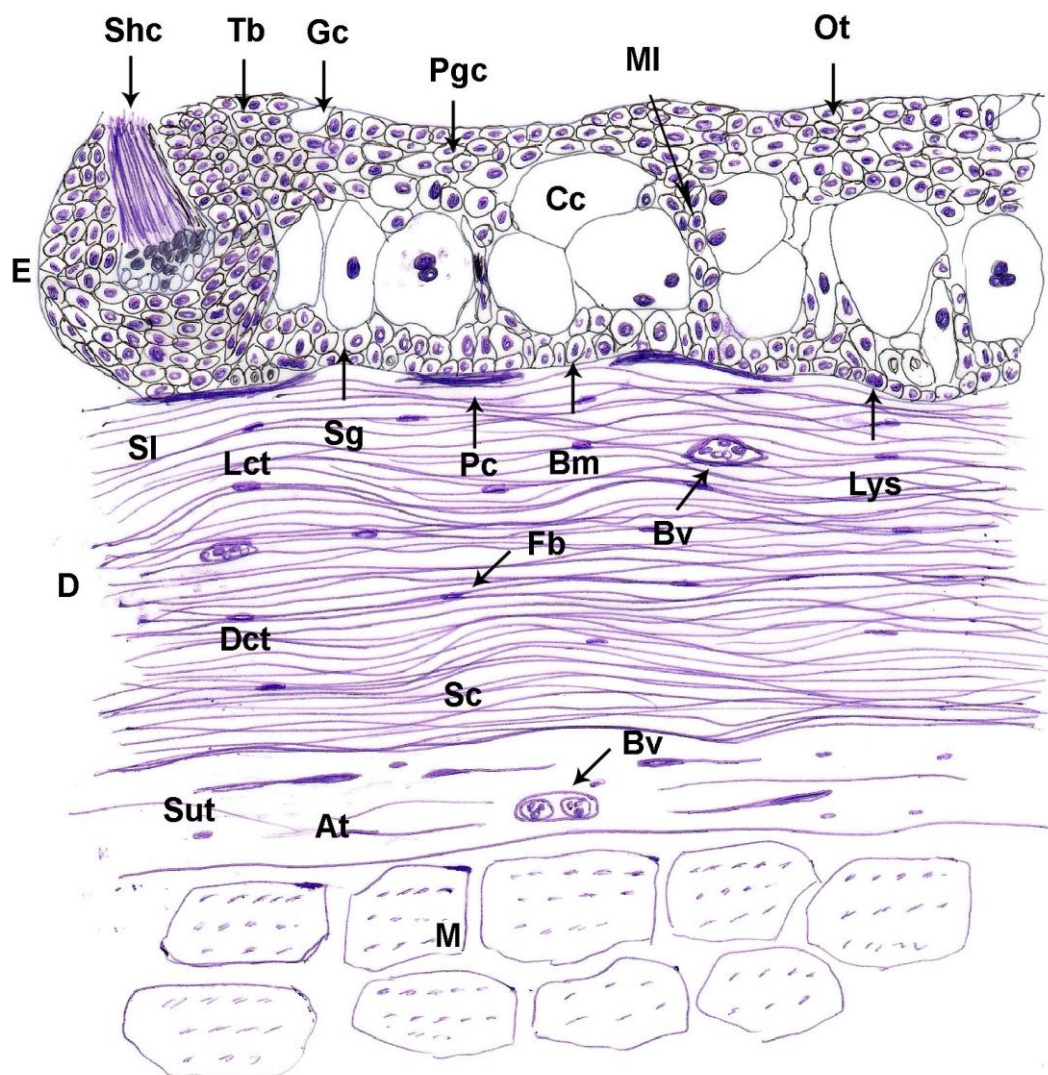

Figure (1). A diagrammatic representation of the integument of *Mystus pelusius* showing its structure organization, (1000 x).

(At)Adipose tissue;(Bm) Basement membrane;(Bv) Blood vessels; (Cc )Club cell;(D) Dermis;(Dct) Dense connective tissue; (E)Epidermis; (Fb) Fibroblast; (Gc) Goblet cell; (Lct)Loose connective tissue; (Lys) Lymphocyte; (M) Muscle; (MI) Middle layer; (Ot) Outer layer; (Pc)Pigment cell; (Pgc)Polygonal cell; (Sc)Stratum compactum; (Shc)Sensory hair cell; (Sg)Stratum germinativum; (Sl) Stratum laxum; (Sut) Subcutis; (Tb) Taste bud.



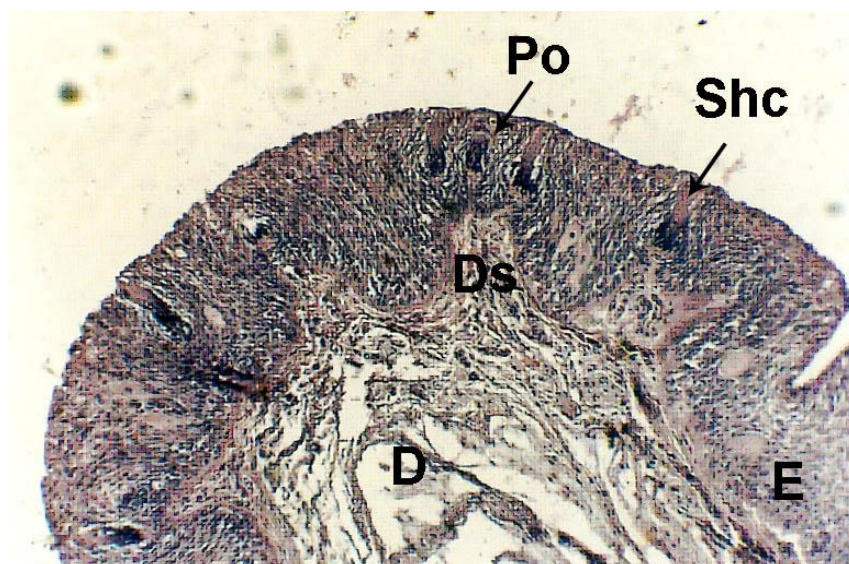

Figure (2). Vertical section of the integument of *Mystus pelusius* at lower lip region showing the general organization, papillary organ and dermal stalk, (PAS) (100X). (D) Dermis ,(Ds) Dermal stalk, (E) Epidermis ,(Po) Papillary organ (Shc) Sensory hair cell

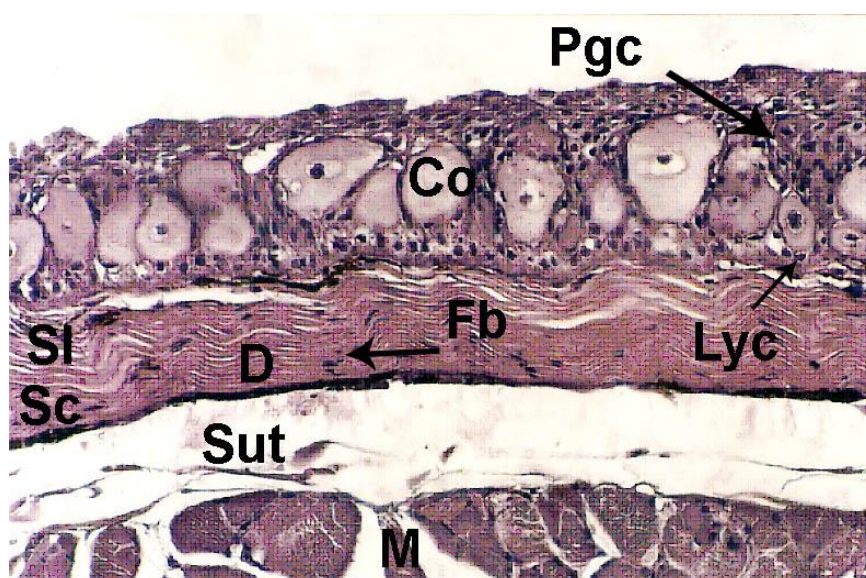

Figure (3). Vertical section of the integument of *Mystus pelusius* at head region showing the different integument layer and the types of cells, (HE) (200X). (Cc) Club cell, (D) Dermis, (Fb) Fibroblast, (Lys) Lymphatic space, (M) Muscle (Pgc)

Polygonal cell, (Sc) Stratum compactum, (Sl) Stratum laxum, (Sut) Subcut



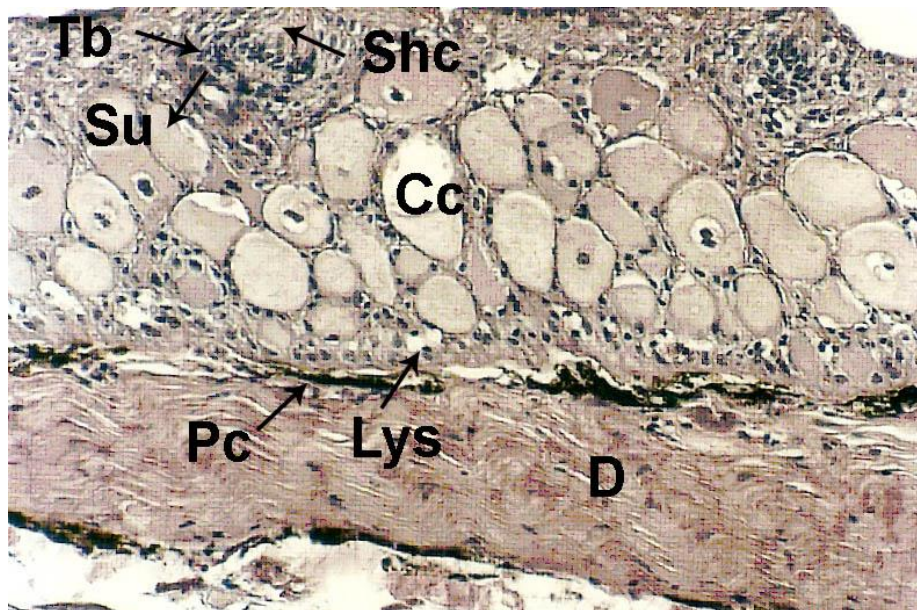

Figure (4). Vertical section of the integument of *Mystus pelusius* at dorsal region of the trunk showing the epidermis layers and the taste bud, (HE) (200X). (Cc) Club cell, (D) Dermis, (Lys) Lymphatic space, (Pc) pigment cell, (Shc) Sensory hair cell, (Su) Supporting cell (Tb) Taste bud

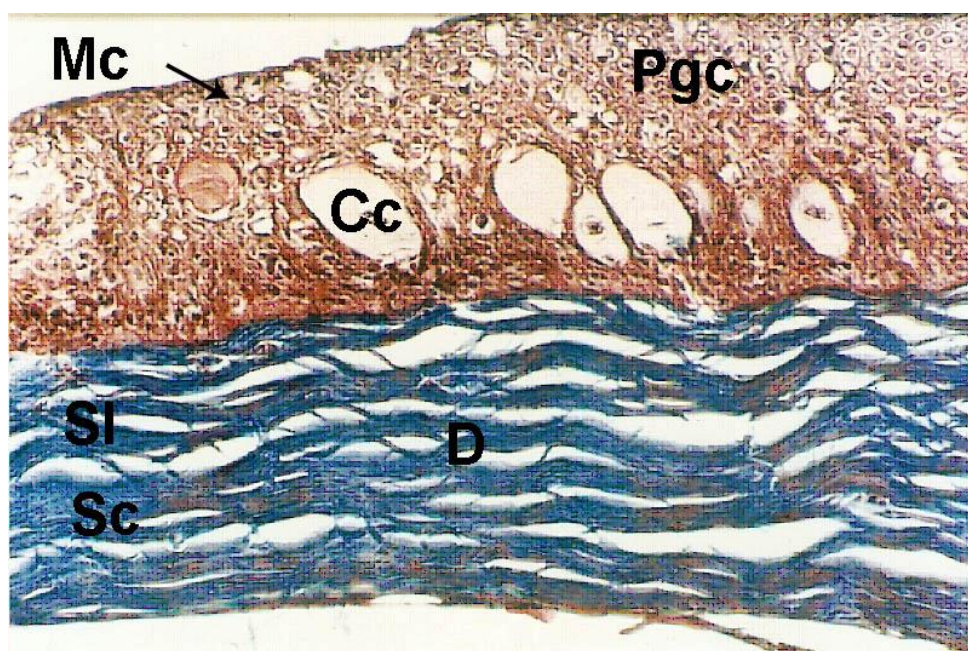

Figure (5). Vertical section of the integument of *Mystus pelusius* at caudal peduncle region showing the cellular layers of epidermis and arrangement of the dermal collagen fibers, (MTC)(200X). (Cc) Club cell, (D) Dermis, (Pgc) Polygonal cell, (Sc) Stratum compactum, (SI) Stratum laxum



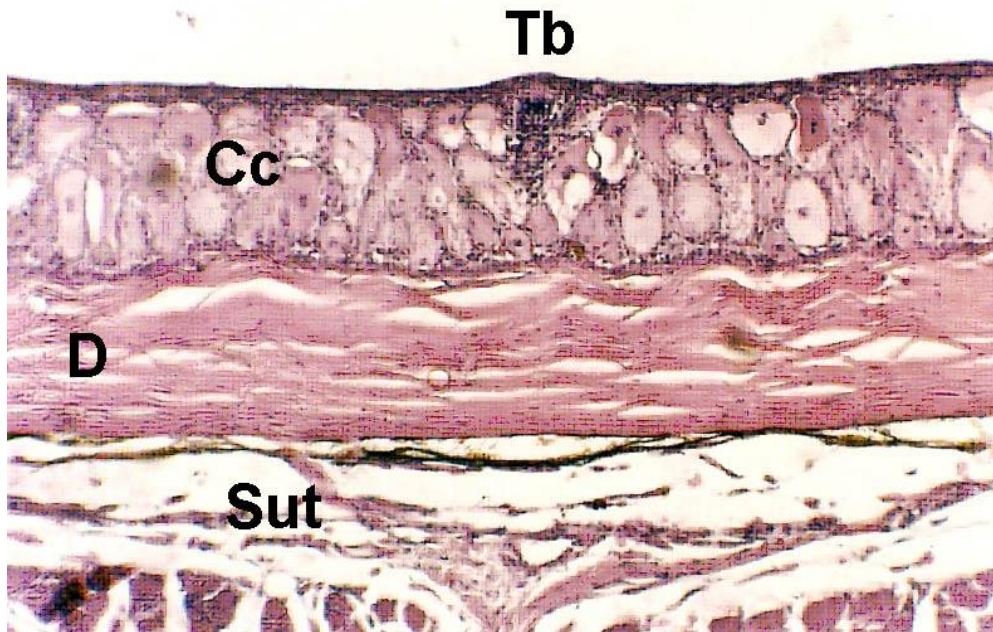

Figure (6). Vertical section of the integument of *Mystus pelusius* at ventral region of the trunk showing the integument layer, the position of subcutis layer, different types of epidermis cells and the position of taste bud,(HE)(100X). (Bv) Blood vessel, ),( Cc) Club cell, (D) Dermis, (Sut) Subcutis, (Tb) Taste bud.

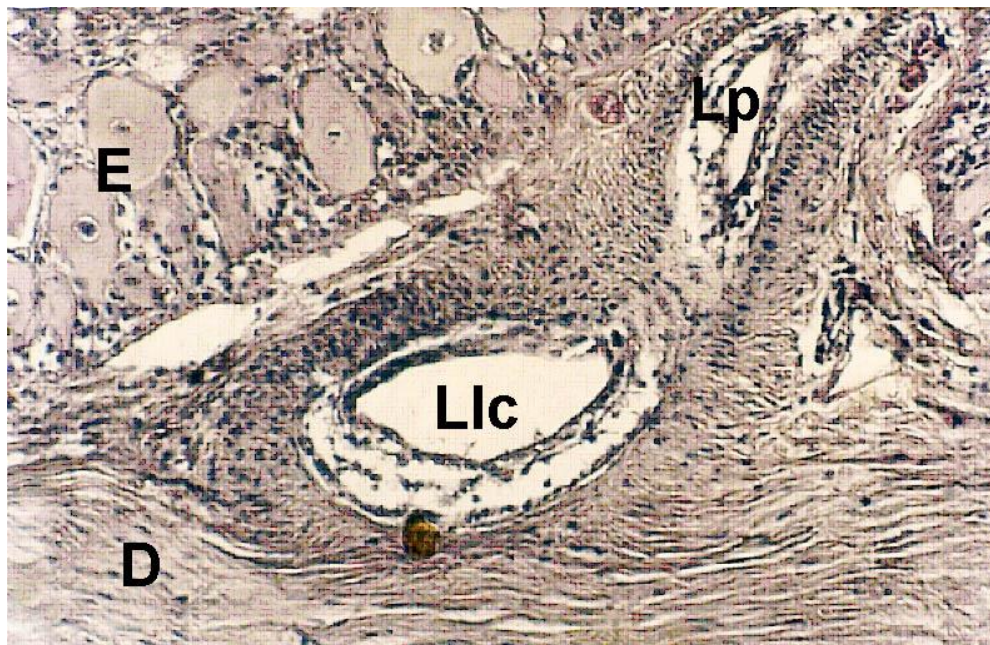

Figure (7). Vertical section of the integument of *Mystus pelusius* at lateral line region showing the connection of the lateralis pore and the lateral line canal, ,(HE)(200X).( E) Epidermis , (D) Dermis, (Llc) Lateral line canal,( Lp) Lateralis pore.



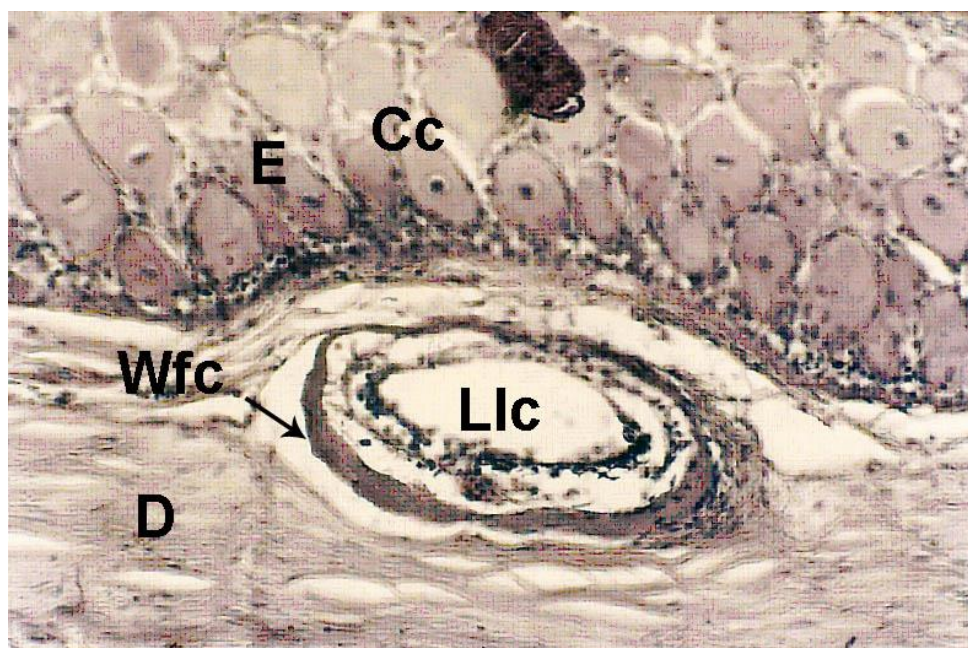

Figure (8) Vertical section of the integument of *Mystus pelusius* at lateral line region showing the white fibrous cartilage which surrounded the lateral line canal , (HE)(200X). (c) Club cell. (D) Dermis, ( E) Epidermis , (Llc) Lateral line canal, (Wfc) White fibrous cartilage.

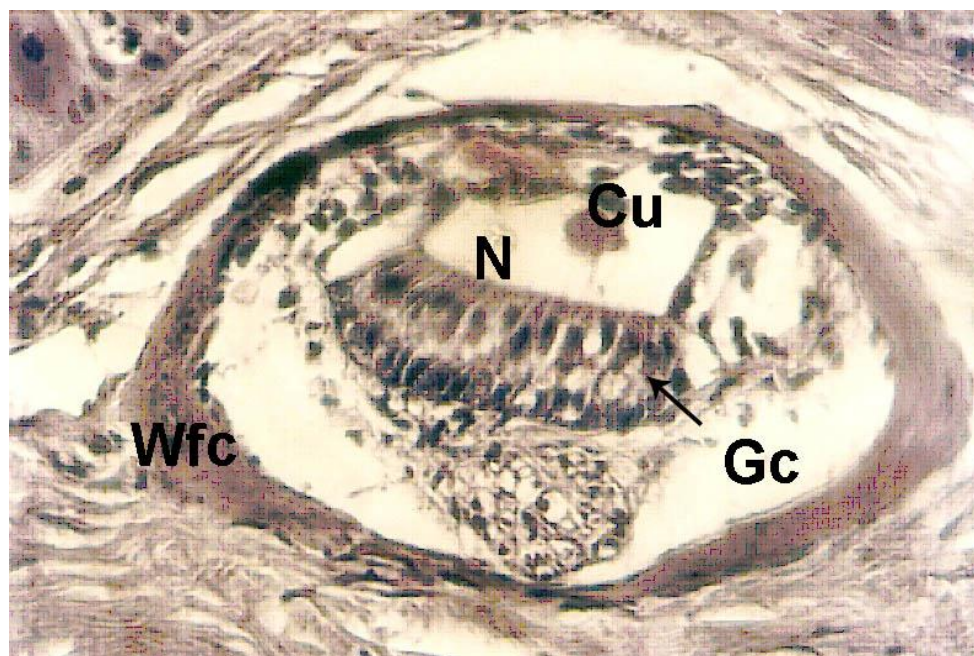

Figure (9) Vertical section of the integument of *Mystus pelusius* at lateral line region showing the Neuromast and its cells and the cupula (HE) (400X).(Cu) Cupula ,(Gc) Goblet cell, (N) Neuromast , ,(Wfc) White fibrous cartilage.