Brilliant Blue- Non Mercuric Schaudinn's Fixative Solutions Wet Mount for Identification of Intestinal Parasites in Stool Specimens

Shahrzad Abdual Sattar Al-Janabi, Yahya Kassim Hasan

ABSTRACT:

BACKGROUND:

Definitive diagnosis of the intestinal parasites requires the demonstration of the organisms or eggs in feces or tissues. Stool specimens should be preserved, stained and microscopically examined. **METHODS:**

Copper sulfate schaudinns fixative (CuSO4SF) solution and zinc sulfate schaudinns fixative (ZnSO4SF) solution were prepared, 2 sets of 5 concentrations (serially diluted) were prepared first set Brilliant blue food color powder (B) was dissolved in CuSO4SF solution

(B-CuSO4SF) solution

second set Brilliant blue food color powder was dissolved in ZnSO4SF solution ($B\-ZnSO4SF$) solution

Merthiolate-iodine-formalin (MIF) preservative and staining solution (control solution) was prepared.

- During one year 85 positive stool samples were collected from patients complaining gastrointestinal tract disorder.
- Stool-CuSO4SF suspension, stool-ZnSO4SF suspension and stool-MIF suspension were prpared from each stool sample.
- Eleven slides were prepared from each stool sample and examined microscopically by wet mount technique,5 slides were prepared from each concentration, on a slide one drop from B-CuSO4SF and one drop from stool-CuSO4SF suspension were mixed.

Another 5 slides were prepared from each concentration, on a slide one drop of B-ZnSO4SF and one drop from stool -ZnSO4SF suspension were mixed.

One wet mount smear was prepared from one drop of stool-MIF suspension (control test). **RESULTS:**

- Both solutions B-CuSO4SF and B-ZnSO4SF were showed similar results, these two solutions were very efficient in preserving and staining trophozoites and cysts of intestinal protozoa, helminth eggs and non parasitic findings in the wet smear of stool specimen during 24h.
- The most appropriate concentration for two solutions were
- 0.2% wt/vol B-CuSO4SF and 0.4% wt/vol B-ZnSO4SF
- During one year B-CuSO4SF and B-ZnSO4SF were very efficient in staining of the intestinal protozoa and helminth eggs.

CONCLUSION:

Both 0.2% wt/vol B-CuSO4SF and 0.4% wt/vol B-ZnSO4SF solutions may be considered as an efficient one step rapid, safe and economical stain of wet mount stool smear for using in the identification of the intestinal parasites.

KEY WORDS: brilliant blue, copper sulfate schaudinns fixative, zinc sulfate schaudinns fixative.

INTRODUCTION:

The detection of the intestinal parasites particularly Entamoeba histolytica (amebiasis is presently one

Dept. of Community Health ,Institute of Medical Technology.

of three most common causes of death from the parasitic diseases the vast majority of these infections

are acquired in the developing world $^{\left(1,\ 2,13\right)}$) and other pathogenic intestinal protozoa, is an important

goal of the clinical microbiology laboratory (3, 4). Today the diagnosis of the pathogenic intestinal protozoa is most commonly attempted by combination of microscopic examination of stool and serological testing^(5,6,7), numerous studies have demonstrated the inadequacies of microscopic examination of E.histolytica and other pathogenic intestinal protozoa^(8,9,10). Better approach than microscopic examination of stool either antigen detection or PCR to detect intestinal protozoa in stool, current antigen detection tests suffer from the need to examine fresh or frozen (unpreserved) stool specimens they are suffer from the fact the antigen detected are denature by fixation of stool, while PCR technique today remain impractical in many developing countries^(11,12,14,15). So that the diagnosis of intestinal parasites still rest primarily on microscopic demonstration of intestinal parasites. There are several factors that adversely affect the results of fresh sample these include delayed delivery to the laboratory (motility of amebae species can cease and trophozoites can 20-30 minutes within difficulty lavs in differentiation between non motile trophozoites and polymorphonuclear leucocytes and epithelial cells) ^(2,16,17,18). For these reasons a long list of staining procedures for wet mounts smears are available to overcome this problems such as iodine wet mount, a preparation using for nutral red, or methylene blue in buffered saline the dye will not affect motility of the amebae by staining the back ground make the amebae easier to seen, protozoan cyst can also stained by malachite green stain or some workers prefer to stains the background leaving the cyst unstained, Nairs buffered methylene blue, this stain is effective in showing nuclear detail and use at low P^H the mount should be examined within 30 minutes and merthiolate-iodine – formaldehyde (MIF) $^{(19,20)}$ Schaulten and yang⁽²¹⁾ demonstrated a much higher recovery of intestinal protozoan in preserved specimens. Several types of preservative solutions are available like Schaudinns fixative (SF), sodium acetate acetic acid formalin (SAF) solution to prevent disintegration of some trophozoites^(22,23,24,25,26,27). In Iraq many attempt were done in preparation of many staining procedures to stain intestinal protozoa and helminth eggs $^{(28,29,30)}$

Both Schaudinns and polyvinyl alcohol (PVA) fixative with mercuric chloride $(Hgcl_2)$ base have been

used to preserved stool specimen for recovery and identification of parasites primarily the intestinal

protozoa ^(31, 32, 33, 34, 35, 36, 37, 38, 39). PVA is a plastic powder that is dissolved in Schaudinns fixative

this plastic powder serve as an adhesive to help glue the stool onto slide when fecal smears are prepared, while the actual fixation occurs with Schaudinns solution as a result of disposal problems related to the use of mercury compounds, many laboratories have been considered switching from mercuric chloride-base to non-mercury-base preservative using copper sulfate or zinc sulfate as a substitute of mercuric chloride ^(40,41).

Brilliant blue food color powder (B) has a number of color index (C.I. NO. 4090) this number identify

the dye and its chemical constituation while the name of the dye may vary with different suppliers. It is

a synthetic dye derived from coal tar ^(42,43,44,45), this food color is in expensive and available in both our local markets and all foreign markets.

The standardization of the stain is also important step which should de taken in consideration after the testing procedure of a given stain.

The aim of this work is to study the characteristics of two solutions as staining solutions of wet mount smears of stool specimen and their efficiency in the identification of intestinal parasites.

First solution

).

Brilliant blue food color powder dissolved in copper sulfate schaudinns fixative olution (B-CuSO4SF). Second solution

Brilliant blue food color powder dissolved in Zinc sulfate schaudinns fixative solution (B-ZnSO4F

MATERIALS AND METHODS:

*ZnSO4SF was prepared (19)

*CuSO4SF was prepared (19)

*MIF solution was prepared ⁽¹⁹⁾ control

*Brilliant blue food color powder (B) was obtained from local market

• Brilliant blue food color powder was dissolved in 2 solutions CuSO4SF (B-CuSO4SF) and nSO4SF (B-ZnSO4SF) and 5 serial concentrations from each solution were prepared started with 1% up to 5% wt/vol.

*During the period between 1-9-2006 to 31-8-2007, 180 stool specimens were collected from patients complaining gastrointestinal tract disorder which they were attending the privet laboratory in Al-Sader city, and only 85 stool specimens were positive (intestinal parasites were present their wet smears, and many stool specimens they have

more than one type of intestinal parasite) which they were selected for this work (table -1)

*As soon as possible 11 wet mount smears were prepared from stool-CuSO4SF suspension, stool-ZnSO4SF suspension and stool- MIF suspension (control test)

*Preparation of 5 wet mount smears of stool-CuSO4SF: from 5 concentrations of B-CuSO4SF 5 drops were distributed on 5 slides on each slides only one drop was added and then each drop was mixed with similar size drop from stool-CuSO4SF then covered with cover glass, by similar method 5 smears were prepared from stool-ZnSO4SF and 5 concentrations of B-ZnSO4SF, and one wet mount smear was prepared from stool MIF suspension (control test), the edges of its cover glass were sealed by finger nail polish.

*Microscopic examination were done for the 11 wet smears directly after their preparation 100X for protozoa and 40X for helminth eggs and larvae.

*According to microscopic examination 2 wet mount smears out of 10 wet mount smears of the same stool sample which they were showed the most suitable results in the identification of the intestinal parasites one from stool-CuSO4SF and the other from stool-ZnSO4SF were selected, the edges of the cover glass of the two slides were sealed by finger nail polish then subjected to the schedule of periodic microscopic examination

• 4 hours after ^{1st} examination., 14 hours after 1st examination.,24 hours after 1st examination.

• Staining capabilities of the 2 solutions B-CuS O4SF and B-ZnS O4SF were followed up, we were keeping all concentrations of these solutions at room temperature, and we were using them in staining of all collected stool samples during one year.

 Table 1: The types, stages and numbers of intestinal parasites which they were identified in 85 wet smears of stool-MIFsuspension

Intestinal parasites	Stage	Number
Amebae species	Trophozoite	14
Amebae species	Cyst	19
Giardia lamblia	Trophozoite	18
Giardia lamblia	Cyst	27
Chilomastix mesinili	Trophozoite	13
Chilomastix mesinili	Cyst	17

RESULTS:

*Brilliant blue food color powder was dissolved completely in CuSO4SF solution and ZnSO4SF solution

• Staining capability of all concentrations of B-CuSO4SF solution and B-ZnSO4SF solution, were very efficient and stable at room temperature during one year.

*The most suitable result in staining of the intestinal parasites, and clear differentiation between leucocytes and protozoan trophozoites and protozoan cysts, particularly in the presence amebae

species trophozoites and cysts were 0.2% wt/vol B-CuO4SF with stool-CuSO4SF and 0.4% wt/vol

B-ZnSO4SF with stool-ZnSO4SF, their smears of the same stool specimen were showed a similarity in staining capability, morphological characteristics and in preservation of the parasitic cells in the wet smear during 24 hours, and the detailed appearance of the main structures inside the stained and unstained protozoan trophozoites, protozoan cysts, leucocytes and semi-digested food

materials were appeared very clear during the whole period of 24 hours (figures 1, 2, 3, 4, 5, 6, 7, 8, 9, 10, 11, 12, 14, 15, 16).

*The microscopic examination of wet mount smears both 0.2% wt/vol B-CuSO4SF with stool-CuSO4SF and 0.4% wt/vol B-ZnSO4SF with stool-ZnSO4SF compared with wet mount smears stool-MIF were revealed that the of morphological characteristic and the number of the intestinal parasites during 24 hours are approximately similar, which they were done from the same stool specimen. And both wet smears were appeared with colorless back ground and the cells were appeared with different levels of stain up take (description of cells coloration bellow). While the wet mount smears of the solutions which have more concentrations than these 2 solutions were appeared with colored back ground and most stained cells were predominantly appeared with one dark color. On the other hand the wet mount

smears of the solutions which have less concentrations than these 2 solutions, were appeared with colorless background and all the cells were predominantly appeared with one pale colors.

Description of different levels of stain up take of stained intestinal parasites :

Amebae species trophozoites. Were appeared stained with stable moderate green color in microscopic examination which was done directly after preparation of stool suspension and in all microscopic examination during 24 hours (table 2),(figures 1).

◆Amebae species cysts. Were appeared as a bright colorless organisms in microscopic examination which was done directly after preparation of stool suspension (table 2) (figure 2)., 4 hours after preparation of stool suspension were appeared with light green color (table 2) (figure 3)., while the period between 14-24 hours after preparation of stool suspension these organisms were appeared with dark green color, (table 2) (figure 4).

◆*G.lamblia* trophozoites These organisms were appeared stained with stable dark green color, in

microscopic examination which was done directly after preparation of stool suspension and in all microscopic examination during the whole 24 hours (table 2) (figure,7).

◆G.lamblia cysts. Were appeared as a bright colorless organisms in the direct microscopic examination (table 2) (figure,8), 4 hours after preparation of stool suspensions the organisms were appeared with light green color (table 2) (figure 9), in the period between 14-24 hours after preparation of stool suspension these organisms were appeared with dark green color, (table 2) (figure 10).

 $\bullet C.mesnili$ trophozoites. These organisms were appeared stained with stable light green color, in microscopic examination which was done directly after preparation of stool suspension and during the whole 24 hours, (table 2) (figure 11).

◆*C.mesnili* cysts. These organisms were appeared as a bright colorless organisms, in microscopic examination which was done directly after preparation of stool suspension and during the whole 24 hours, (table 2) (figure) Table 2: Descriptive table represent the various levels of stain up-take and the colors of some intestinal protozoa human elements which were recognized in the wet mounts smears of 0.2% wt/vol B-CuSO4SF with stool-CuSO4SF, which they were microscopically examined according to the schedule of the periodic microscopic examination.

· .	Colors of some intestinal protozoa								
Organism The schedule of microscopic examination according to the period of preparation of .the wet mount smear of 0.2% wt/vol B-CuSSF with Stool-CuSSF	Trophozoite	Cyst	Trophozoite	Cyst	Trophozoite	Cyst	Leukocyte	Semi digested food particle	
Direct	Moderate green	Unstained bright colorless	Light green	Unstained bright colorless	Moderate green	Unstained bright colorless	Dark green	Dark green	
After 4h	Moderate green	Light green	Light green	Unstained bright colorless	Moderate green	Light green	Dark green	Dark green	
After 14h	Moderate green	Moderate green	Light green	Unstained bright colorless	Moderate green	Moderate green	Dark green	Dark green	
After 24h	Moderate green	Moderate green	Light green	Unstained bright colorless	Moderate green	Moderate green	Dark green	Dark green	

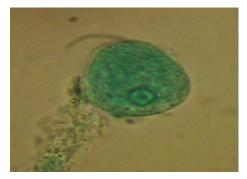

Figure 1: Amebae species trophozoite was recognized in the wet mounts smear of 0.2% wt/vol B-CuS O4SF with stool-CuSO4SF which was examined directly after preparation of the smear and of all periodic examination during24 hours . The organism is appeared stained with moderate green color. The arrows indicate the internal details of the organism. Objective 100 X

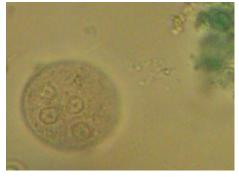

Figure 2: Amebae species cyst (quadranucleated) was recognized in the wet mounts smear of 0.2% wt/vol B-CuSO4SF with stool-CuSO4SF, which was examined directly after preparation of the smear, The organism is appeared unstained. The arrows indicate the internal details of the organism. Objective 100 X.

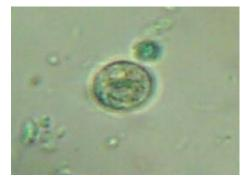

Figure 3: Amebae species cyst (uninucleated) was recognized in the wet mount smear of 0.2% wt/vol B-CuSO4SF with stool-CuSO4SF, which was examined after 4h of preparation of the smear and of all periodic examination. The organism is appeared stained with light green color. The arrows indicate the internal details of the organism. Objective 100 X.

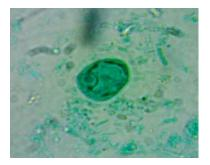

Figure 4: Amebae species cyst (uninucleated) was recognized in the wet mount smear of 0.2% wt/vol B-CuSO4SF with stool-CuSO4SF, which was examined after 14 and 24h of preparation of the smear. The organism is appeared stained with moderate green color. The arrows indicate the internal details of the organism. Objective 100 X.

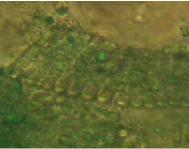

Figure 5: A particle of semi digested food material, which was recognized in the wet mounts smear of 0.2% wt/vol B-CuS O4SF with stool-CuSO4SF the smear was examined directly after preparation of smear and of all periodic examination during 24h the particle was stained with light green color. Objective. 100X.

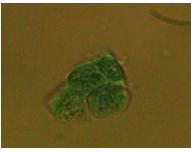

Figure 6: A clump of leucocytes was recognized in the wet mounts smear of 0.2% wt/vol B-CuO44SF with stool-CuSO4SF, which was examined directly after preparation of smear and of all periodic examination during 24h.The cell is appeared stained with dark green color. Objective 100 X.

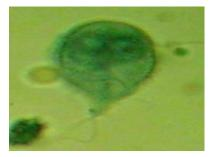

Figure 7: Giardia lamblia trophozoite was recognized in the wet mounts smear of 0.2% wt/vol B-CuSO4SF with stool-CuSO4SF directly afte preparation of the smear and of all periodic examination during 24h. The organism is appeared stained with moderate green color. The arrows indicate the internal details of the organism. Objective 100 X.

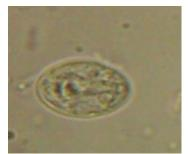

Figure 8: Giardia lamblia cyst was recognized in the wet mounts smear of 0.2% wt/vol B-CuSO4SF with stool-CuSO4SF, which was examined directly after preparation of the smear and of all periodic examination during 24h. The organism is appeared unstained stained. The arrows indicate the internal details of the organism. Objective 100 X.

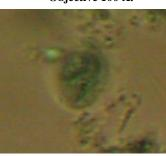

Figure 9 :*Giardia lamblia* cyst was recognized in the wet mounts smear of 0.2% wt/vol B-CusO4SF with stool-CuSO4SF, which was examined 4h after preparation of the smear. The organism is appeared stained with light green color. The arrows indicate the internal details of the organism. Objective 100 X.

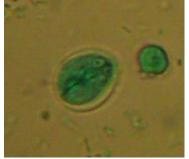

Figure 10 :*Giardia lamblia* cyst was recognized in the wet mounts smear of 0.2% wt/vol B-CuSO4SF with stool-CuSO4SF which was examined after 14h and 24 h after preparation of the smear. The organism is appeared stained with moderate green color. The arrows indicate the internal details of the

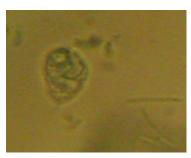

Figure 11: Chilomastix mesnili trophozoite was recognized in the wet mounts smear of 0.2% wt/vol B-CuS O4SF with stool-CuSO4SF, which was examined directly after preparation of the smear and of all periodic examination during 24h . The organism is appeared stained with light green color. The arrows indicate the internal details of the organism. Objective 100 X.

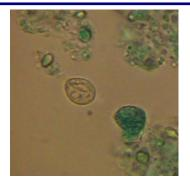

Figure 12: Chilomastix mesnili cyst was recognized in the wet mounts smear of 0.2% wt/vol B-CuSO4SF with stool-CuSO4SF, wt/vol.

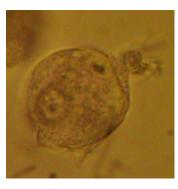

Figure 13: Amebae species trophozoite which was recognized in the wet mounts smear of stool-MIF suspension, the smear was examined directly after preparation of stool suspension of all periodic examination during 24h. The organism is appeared stained. Arrows indicate the internal details of the cell. Objective 100X.

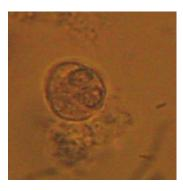

Figure 14 : Amebae species cyst which was recognized in the wet mounts smear of stool-MIF suspension, the smear was examined directly after preparation of the suspension and during 24h , The organism is appeared stained . Arrows indicate the internal details of the cell. Objective 100 X.

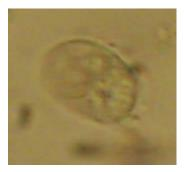

Figure 15:G.lamblia trophozoite which was recognized in the wet mounts smear of stool-MIF suspension, the smear was examined directly after preparation of stool suspension of all periodic examination during 24h. The organism is appeared stained. Arrows indicate the internal details of the cell. Objective 100 X.

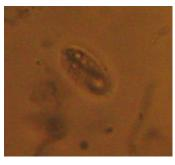

Figure 16 :G.lamblia cyst which was recognized in the wet mounts smear of stool-MIF suspension, the smear was examined directly after preparation of stool suspension and of all periodic examination during 24h. The organism is appeared stained. Arrows indicate the internal details of the cell. Objective 100 X.

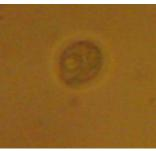

Figure 17 :C. mesnili cyst which was recognized in the wet mounts smear of stool-MIF suspension, the smear was examined directly after preparation of stool suspension and of all periodic examination during 24h. The organism isappeared stained. Arrows indicate the internal details of the cell. Objective 100 X.

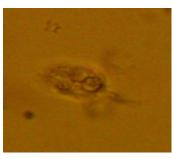

Figure 18 :C. mesnili trophozoite which was recognized in the wet mounts smear of stool-MIF suspension, the smear was examined directly after preparation of stool suspension and of all periodic examination during 24h . The organism is appeared stained. Arrows indicate the internal details of the cell. Objective 100 X.

DISCUSSION:

Both concentrations of the two wet mount smears 0.2% wt/vol B-CuSO4SF with stool-CuSO4SF and 0.4% wt/vol B-ZnSO4SF with stool-ZnSO4SF were showed high efficiency in preservation of parasitic and non-parasitc findings that found in 2 stool smears, and these organisms were appeared very clear during the period of at least 24h, this may suggest that the Brilliant blue powder when dissolved in CuSO4SF and ZnSO4SF has a weak contraindication effects on the preservation capability of the 2 solutions which tends to produce fewer osmotic effects changes in the organisms leads to decrease the distortion of protozoa and helminthes ova and larvae (46,47,48,49) Another interesting point regarding the efficiency of 0.2% wt/vol B-CuSO4SF and 0.4% wt/vol B-ZnSO4SF concentrations is the variability of stain uptake which provide specificity in coloration for each type of cell or organism when examined in the stained wet smears, for example amebae species and G. lamblia cysts was stained light green color after 4h of preparation of the 2 smears, and during the period between 14h to 24h after preparation of the two smears was appeared with dark green color, while C. mesnil cyst in the two smears never stained and appeared as a bright colorless organism during 24h this may be due to the nature of the cystic wall of each organism, the cystic wall of G. lamblia is describe as a thin hyaline membrane, whereas cystic wall of C. mesnili is describe as a thick hyaline wall⁽⁵⁰⁾ On the other hand osmosis and capillarity are simple physical forces which are considered by some workers as being at least partly responsible for penetration of some stains into the porous tissue⁽⁴³⁾ The variability in stain up take makes the differentiation between leucocytes which stained with dark green color and both protozoan trophozoites which either appeared with light green or moderate green color, and protozoan cysts which appeared either unstained as a bright colorless organisms or stained with light green or moderate green, is very easily particularly in the presence of amebae organisms (both trophozoites and cysts), this unique characteristic may play an important role in reducing the problems of confusions between these three types of cells. Many investigators were reported that there are several factors that adversely affect the results of microscopy. These include delayed delivery of stool samples to the laboratory (motility can cease and trophozoites can lyses within 20 to 30 minutes) leads to difficulty in differentiation between non motile trophozoites from polymorphnuclear leucocytes, macrophages and tissue cells^(47,51). The points which needs further investigations as the detailed standardization since it has been suggested by several authors that this process is an important one for any given stain to be tested^(52,53). In addition to that the photocolorimetric study of the stain is another point which needs farther future investigations because it reflects the ability of the stain regarding turbidity, change in color, properties, fungal and bacterial growth or formation of surface impurities layer.

The results presented in this work has demonstrated that both 0.2% wt/vol B-CuSO4SF and 0.4% wt/vol B-ZnSO4SF. solutions has the ability to provide dual function with high efficiency, the preservation of all parasitic and non parasitic findings (protozoan trophozoites and cysts, helminthes ova, leucocytes, semi-digested food materials) which may be present in the wet smear of stool specimen during 24h and they are also efficient staining solutions which provides precise identification and differentiation of intestinal protozoa (trophozoites and cysts), helminth ova and human elements (leucocytes and semi-digested food particles).

CONCLUSION:

Our final conclusion is that both 0.2% wt/vol B-CuSO4SF and 0.4% wt/vol B-ZnSO4SF solutions may be considered as an efficient one step rapid, safe, stable for at lest one year, have a simple method of preparation and they are economical stains of wet mount stool smear for using in the identification of the intestinal parasites.

REFERENCES:

- 1. Anonymous. Amoebiasis. Wkly. Epidemiol. Rec: 1997; 72:97-99.
- 2. Walsh, J.A : Problems in recognition and diagnosis of amebiasis , estimation of the global Magnitude of the morbidity and mortality, Rev . Infect. Des. 1986;8:228-38.
- **3.** Fotedar, R., Stark, D., Beebe, N., Marriot, D. : Laboratory Diagnostic Techniques for Endameba Species. Clin.Microbiol. Rev. 2007;20:511-32.
- 4. Kebede, A., Polderman, A.M., Okeke, I. N., IOjo, O., Lamikanra, A., : Etiology of acute diarrhea in adults in southwestern Nigeria. J. Cin. Microbiol. 2004;42: 3909-10.

- Chang, S. Y., Sun, H. Y., Ji, D., Lo, Y. C., Wu, Liu, P. Y. : Cost effectiveness of Detection of Intestinal Amebiasis by using serology and Specific Amebic Antigen Assays Among Persons with or without Human Immunodefficiency Virus Infection. J. Cin. Microbiol. 2008 ;46: 3007-79.
- Buss, S., Kabir, M., Petri, W. A. Jr., Haque, R.: Comparison of two immunoassays for detection Of *Entamoeba histolytica*. J. Cin. Microbiol. 2008;46: 2778-79.
- 7. Van Doorn, H. R., Hofwegen, H., Koelewijn, Gilis, H., Peek, R. : Use of rapid dipstick and latex agglutination tests, and enzyme-Linked immunoassay for serodiagnosis of amebic liver abscess amebic colitis, and *Endameba histolytica* cyst passage, J. Cin. Microbiol. 2005;43: 4801-6.
- Leo, M., Haque, R., Kabir, M., Roy, S., Petri, W. A. Jr.: Evaluation of Endameba histolytica antigen and antibody point-of-Care tests for rapid diagnosis of amebiasis J. Cin. Microbiol. 2006 ;44: 4569-71.
- **9.** Haque, R., I. K.M. Ali, C. G. Clark, and W. A. Petri, Jr.: A case report Endameba moshkovskii Infection in Bangladeshi child. Parasitol. Int. 1988;47: 201-2.
- **10.** Li, E., and S.L. Stanly, Jr., Protozoa. Amebiasis. Gasteroenterol. Clin. North Am. 1996;25:471-92.
- **11.** Stark, D., Van Hal, Fotedar, R. : Comparison of stool antigen detection kits to PCR for dignosis of amebiasis J. Cin. Microbiol. 2008;46: 1678-81.
- **12.** Hung, C-C., Sun, H. Y., Chang.S.C.: Litter of the Editor, AM. J. Trop Med Hygen 2006; 75: 775-75.
- **13.** Samie, A., OBI, L. C., Bessong, P. O.: Prevalence and species and species distribution of of E. dispar in the venda region Limpopo south Africa , Am .J. Trop.Med Hyg., 2006;75: 775-75.
- Qvarnstrorn, Y., James, C., Xayavong, M., Holloway, B. P. : Comparison of realtimePCR protocols for differential laboratory diagnosis of amebiasis. J. CLin. Microbiol. 2005;43: 5491-97.
- **15.** Wang. Z., Vora, G., J., Stenger, D. A. : Detection and genotyping of *Endameba histolytica Endameba dispar*, Giardia lamblia and cryptosporidium parvum by oligonucleotide Micrdarray. J. CLin. Microbiol. 2004; 42: 3262-71.

- **16.** Shetty, N., and T. Prabhu : Evaluation of faecal preservationand staining methods in the dignosisof acute amoebiasis and Girdiasis J. CLin. Pathol. 1988;41: 694-99.
- **17.** Krogstad, D. J., H.C. Spencer, Jr., G. R. Healy, : Amebiasis epidemiologic studies in the United states. Ann. Intern. 1987:1971-74.
- Garcia, L. S. and D. A. Brukner : Diagnostic medical parasitology. 3rd edition, 1997, A S M., Press Washington, D.C.
- **19.** Fimls, M. C.,: :Medical laboratory manual tropical countries, V. 1 1st edition Press Stephan Austi and sons . 1981:155-56.
- 20. Forbs, B.A., Sahm, D.F., Wiessfild, A. W.: Bailey and Scotts, Diagnostic Microbiology 10th edt, , press Mosdy 1998: 793.
- **21.** Gardner, B. B., Del, D. J., Fenn, J. and Hengesbaugh, J. H. : Comparison of direct wet mount and Trichrom staining technique for detecting *Entamoeba* species trophozoites in stool. in. Microbiol.1980; 12: 656-57.
- **22.** Velat, C.A., Weintein, P.P. and Otto, G. F. : A stain for the rapid differentiation of trophozoites of intestinal ameba in fresh, wet preparations, Amer. J. Trop. Med. 1950;30:43.
- 23. Sapero, J. J.,and Lawless, D.K.: The MIF. Stain – preservative technique for the identification of intestinal protozoa, Amer. J. Trop. Med. Hygen. 1953;2: 613.
- **24.** Cheesbrough. M, : Medical laboratory manual for tropical countries. 1981;1,1st:138 edi. Stephen and Sons, Ltd, Hertford.
- **25.** Gillsspie. S.H., Hawkey. P. MP., Medical parasitology a practical approach. Oxford University press. 1995: 125-26.
- **26.** World health organization, Basic laboratory methods in medical parasitology . WHO library cataloguing publication data. 1991:10-15: 71-72.
- 27. World health organization, manual for laboratory investigations of acute enteric infections. 1987, CDC, B 3.3, rev. 1: 6.
- All-Saady, A. A., Al-Saraf, A. M. J., and Al-Saqur, I. M. : The use of alcoholic extract of *Lawsunia inermis* (henna) as a stain for eggs, cysts, and trophozoites of some parasites. J, Biol. Sci. ,Baghdad University. 1993; 2: 2.
- **29.** Ali, N. H., Al-Janabi, Sh. A. : A new stain for parasitic and helminth eggs, extracted from the roots of fuwa plant *Ruba tinctorumi*. J, Common. Med. 1994; 7: 2.

- **30.** Ali, N. H., Shlemoon, F. H., and Alwan, Z. H.: The use of watery and alcoholic extracts of Lawzena powder to stain different parasitic protozoa and helminth eggs. J, Common. Med. 1994; 7.
- **31.** Brooke, M.M., : PVA fixative technique in laboratory confirmation of amebiasis, Triangle, 1960; 4: 326- 35.
- **32.** Brooke, M.M. and M. Goldman. Polvenal alchohol fixative as a preservative and adhesive for protozoa In dysenteric stools and other liquid materials. J.Lab.Clin, Med. 1949; 34: 1554-60.
- **33.** Committee on eduction, American society of Parasitologists. Procedures suggested for use in examination of clinical specimens for parasitic infection. J. Parasitol. 1977;63: 959-60.
- **34.** Garcia, L. S. and T. C. Brewer, and D. A., Bruuckner, : A comparison of the formalin– ether concentration and trichrome stained smears methods for recovery and identification of intestinal protozoa, Am. J. Med. Technol. 1979;45: 932-35.
- **35.** Garcia, L. S. and D. A., Bruuckner, : Diagnostic medical parasitology , 1988 Elsevier, New york.
- **36.** Garcia, L. S., and M., Voge, : Diagnostic clincal parasitology . 1. Proper specimens collection and processing, Amer. J. Med .techno, 1980;46 : 459-67.
- **37.** Isengberg, H. D. : Clinical microbiology procedures hand book section 7. Parasitology American society for Microbiology 1992, Washington, D.C.
- **38.** Meliven, D. M., and Brooke, M.M. : Laboratory procedures for the diagnosis of intestinal parasites Department of health education and Walfare Publications, no. (CDC), 1982:82-8282. Washington, D.C.
- 39. Parasitology subcommittee microbiology section of scientific assembly . American society for medical technology. : Recommended procedures for diagnosis of parasitic infections. Am. J. Med. Technol 1978; 44: 1101-6.
- **40.** Garcia, L. S., Shimizu, R. Y., Shmu, A., : Evaluation of intestinal protozoan morphology in polyvinyl alcohol in preservative : Comparison of zinc sulfate-and mercuric chloride based compound for use Schaudinns fixative, J. CLin. Microbiol, 1993: 307-10.

- **41.** Garcia, L. S., Shimizu, R. Y., D. A., Bruuckner, T. C. Brewer, : Evaluation of intestinal parasite morphology in polyvinyl alcohol preservative, comparison of copper sulfate and mercuric chloride bases for use in Schaudinns fixative, J. CLin. Microbiol, 1983; 17: 1092-95.
- **42.** Clark, G. Staining procedures.. 4th edition Williams and Wilkins Baltimore London, 1979: 8.
- **43.** Baker, F. J. and Silverton, R. E. : Introduction to medical laboratory technology., The English language book society , and Butterworths, London, 1978: 385.
- 44. <u>http://www.wikipedia.org/wiki/Brilliant_Blue</u> <u>FCF2006</u>
- **45.** Bahr, G. E. ,Bortels, P.H., Bibbo, M., Nicholas, M. W. : Evaluation of papnicolau stain for computer assisted cellular pattern recognition, Acta. Cytol. 1973: 106-12.
- **46.** Scholten, T. H.: An improved technique for the recover of intestinal protozoa. J., Parasitol. 1972;58: 633.
- **47.** Proctor, E. M. : Laboratory diagnosis of amoebiasis. Clin. Lab. Med. 1991;11:829.
- Garcia, L. S., and Bruker, D. A. : Diagnostic medical parasitology.3rd edi, ASM. Press. Washington, D.C. 1997: 622.
- **49.** Doganci, L., Tanyuksel, M. and Doganei, T.: Accurate diagnosis is essential for amebiasis. World journal, Gastroenterol. 2004; 10: 1231.
- **50.** Faust, E. C., Beaver, P. C. ,Jung, R. C. , animal agents and vector of human. 1975 :26-27.
- **51.** Walsh, J. A. : Problem in recognition and diagnosis of amebiasis : estimation of global magnitude of morbidity and mortality, Rev. infect, Dis. 1986; 8: 228.
- **52.** Turener, J. N., and Colins, D.N. : Standard specimens for stain calibration, application Analyt, Quant., cytol, Histol. 1987; 9 : 521.
- **53.** Wittkind, I. H. : On the nature of the (RG) staining and effect in standardization and quantitation of diagnostic staining in cytology. Colomb press leyden, Nether lands 1986: 98.